# Muskulatur

*Die wichtigsten quergestreiften Muskeln*

- *M. deltoideus*  
Deltamuskel



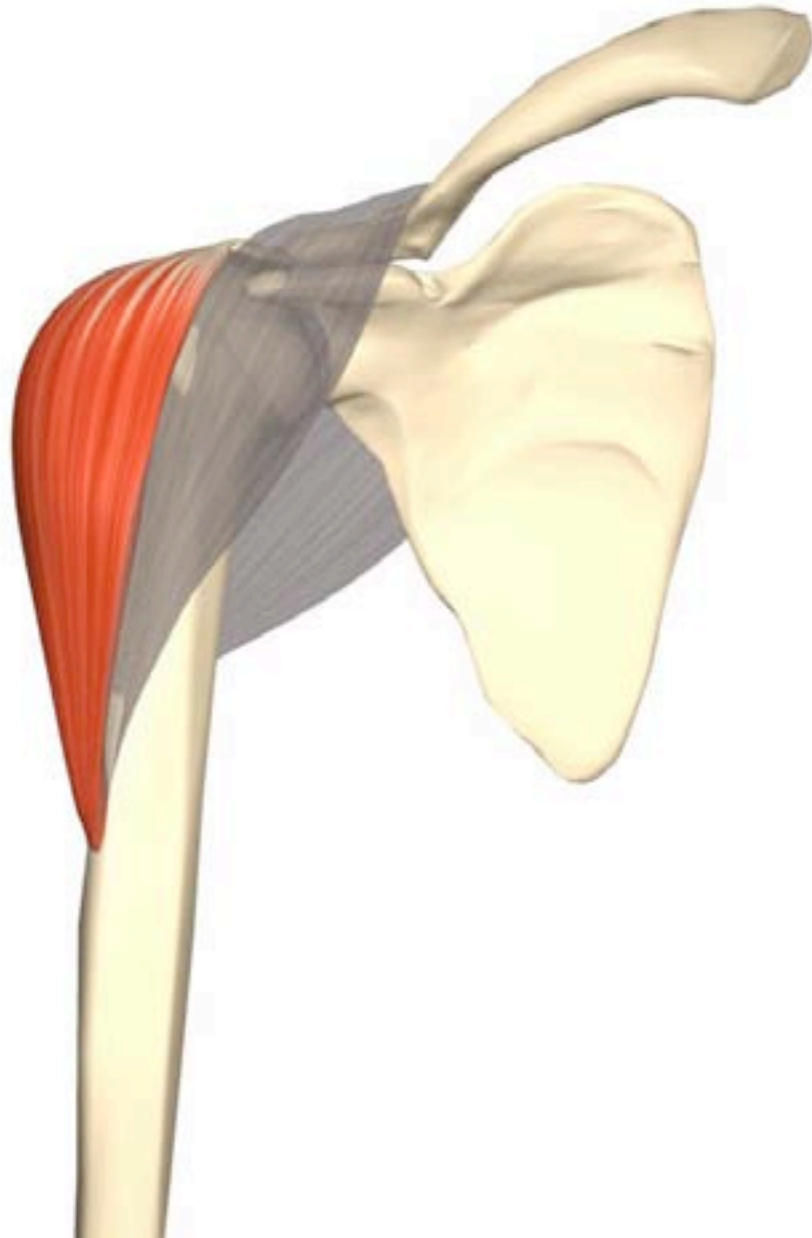

- *M. teres minor*  
Kleiner Rundmuskel



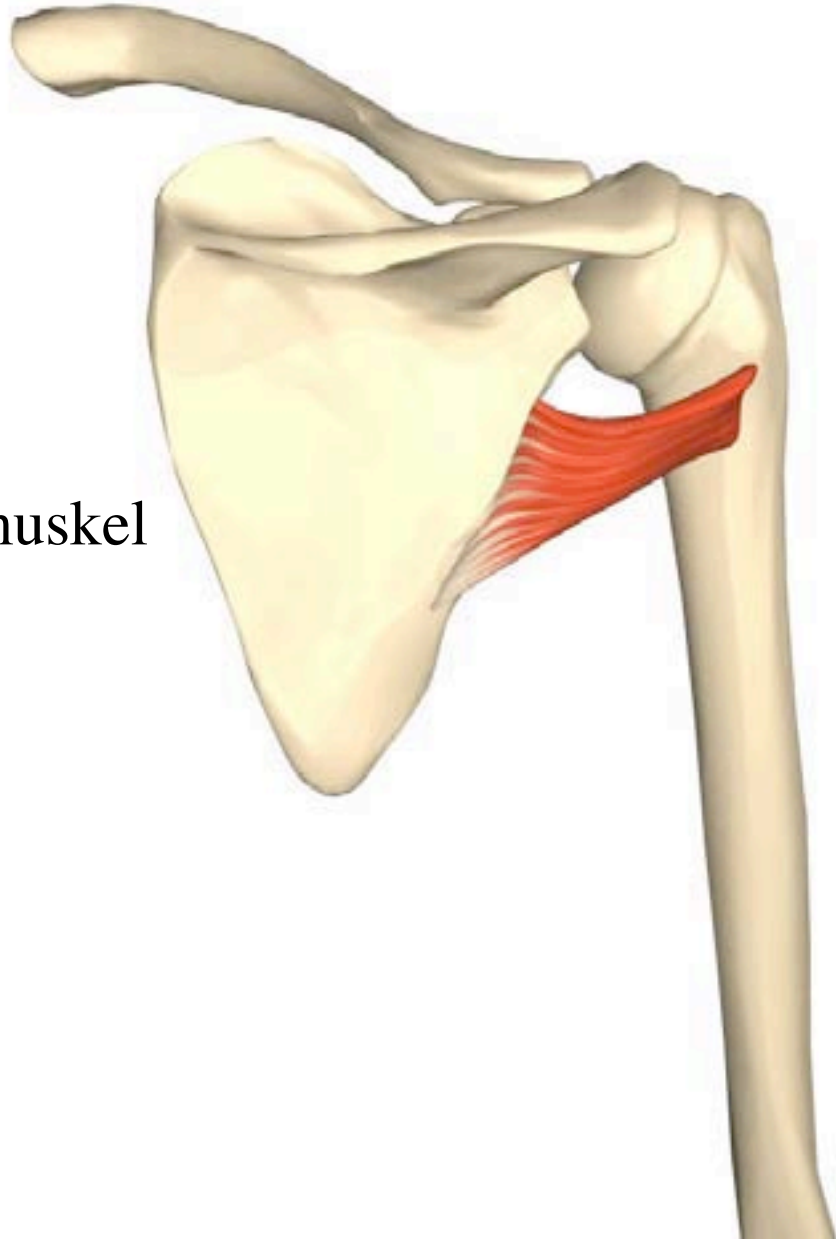

- *M. teres major*  
Großer Rundmuskel



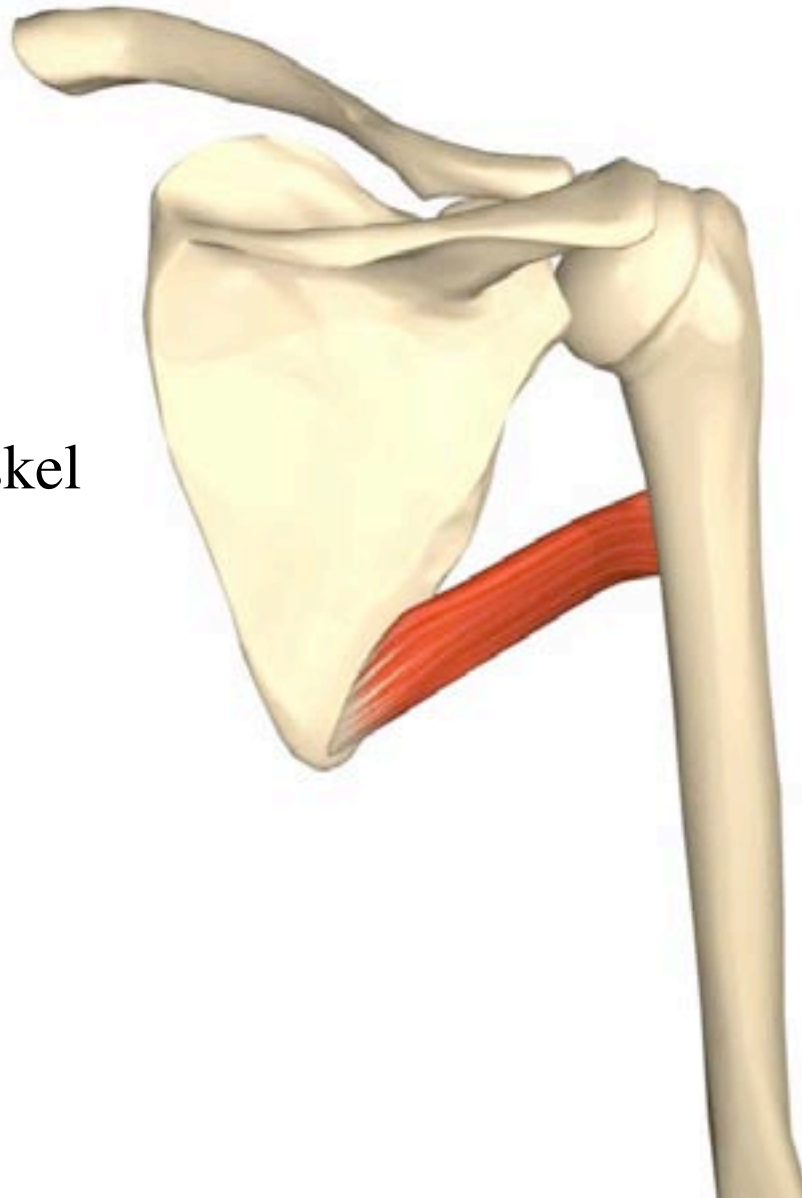

- *M. subscapularis*  
Unterschulterblattmuskel



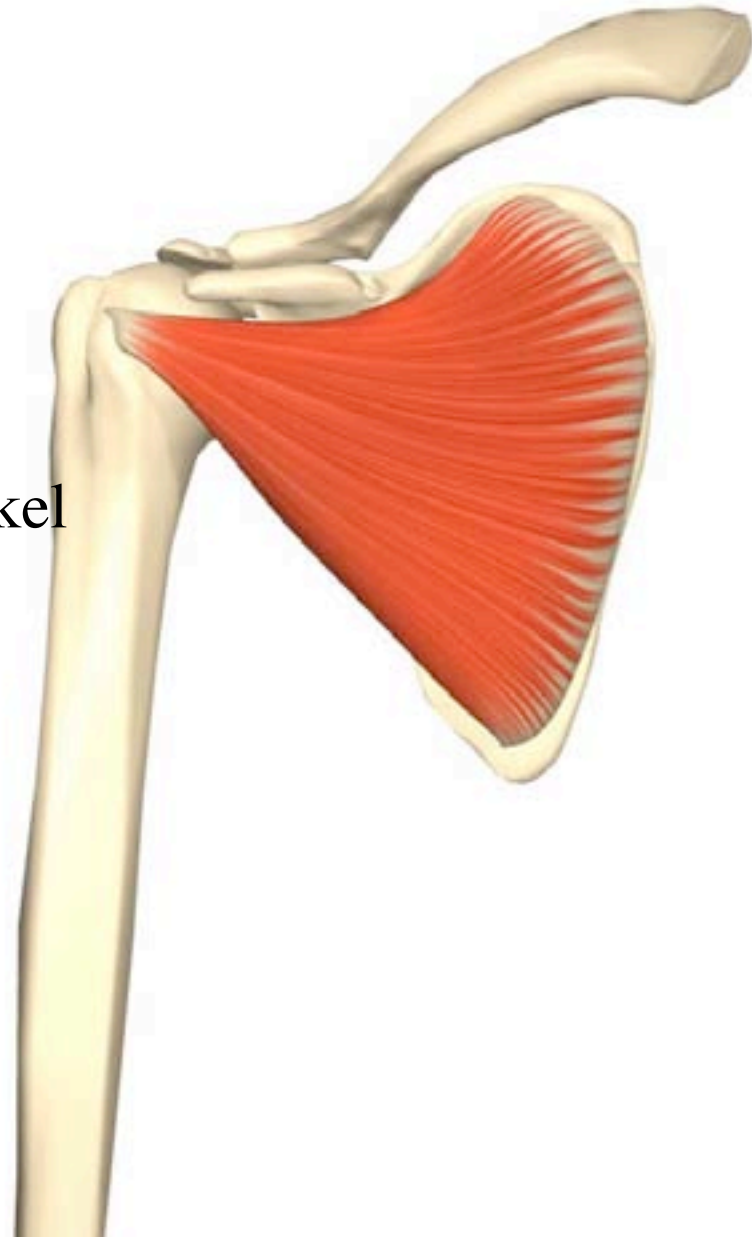

- *M. infraspinatus*  
Untergrätenmuskel



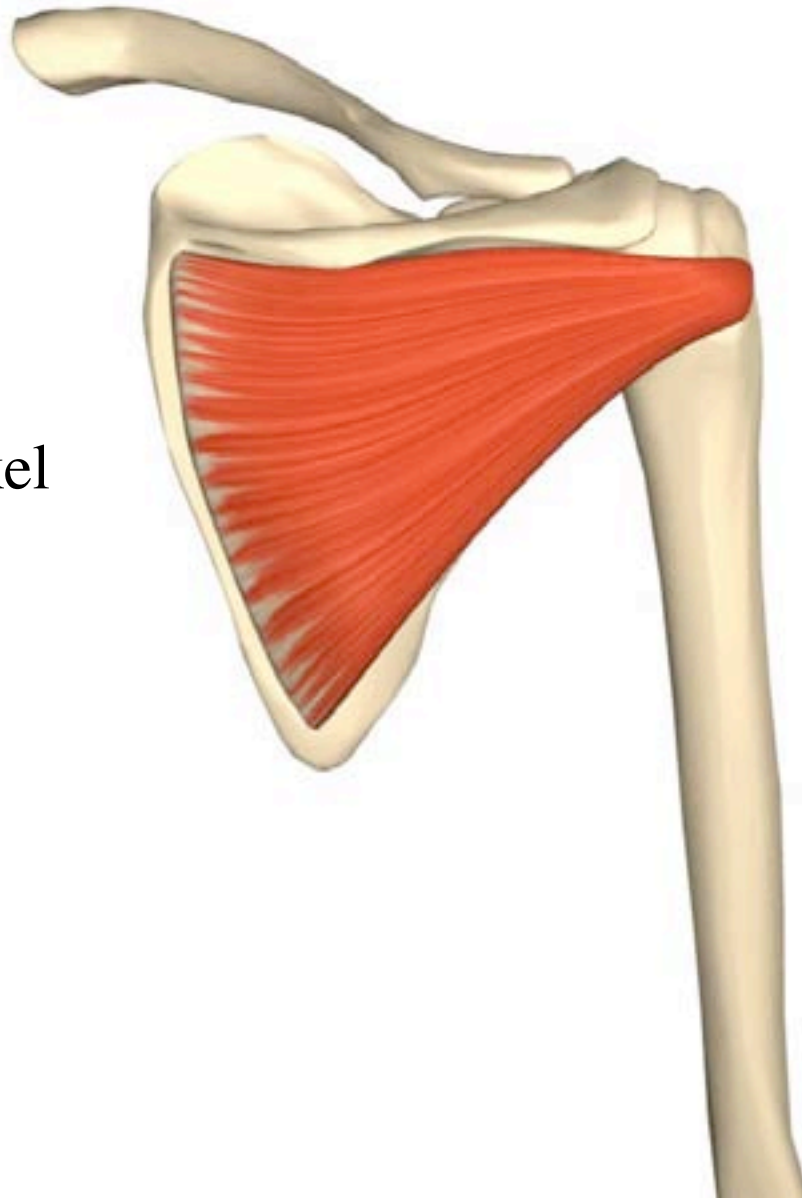

- *M. supraspinatus, M. infraspinatus*  
Ober-, Untergrätenmuskel

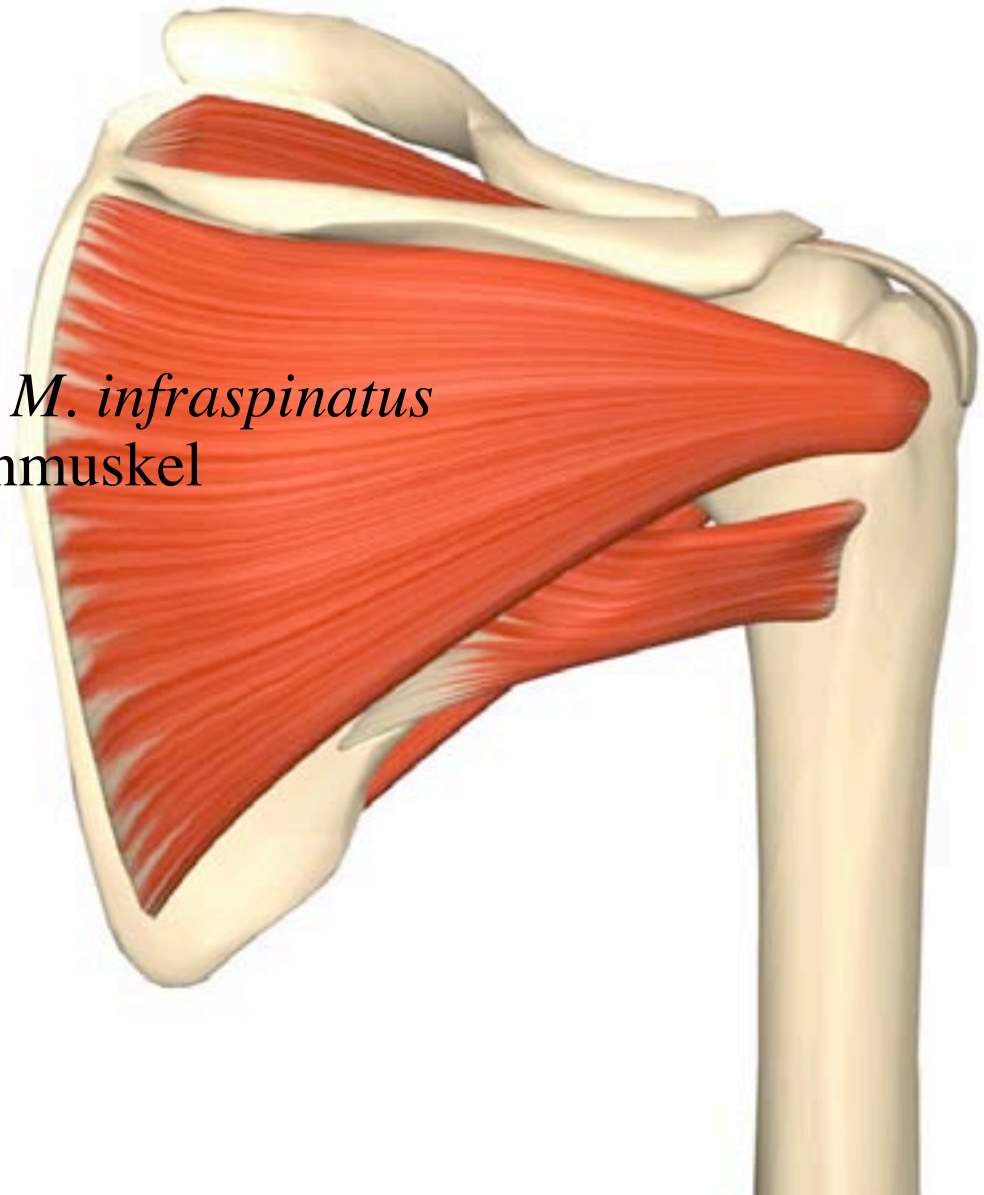

- *M. rhomboideus*  
Rautenmuskel

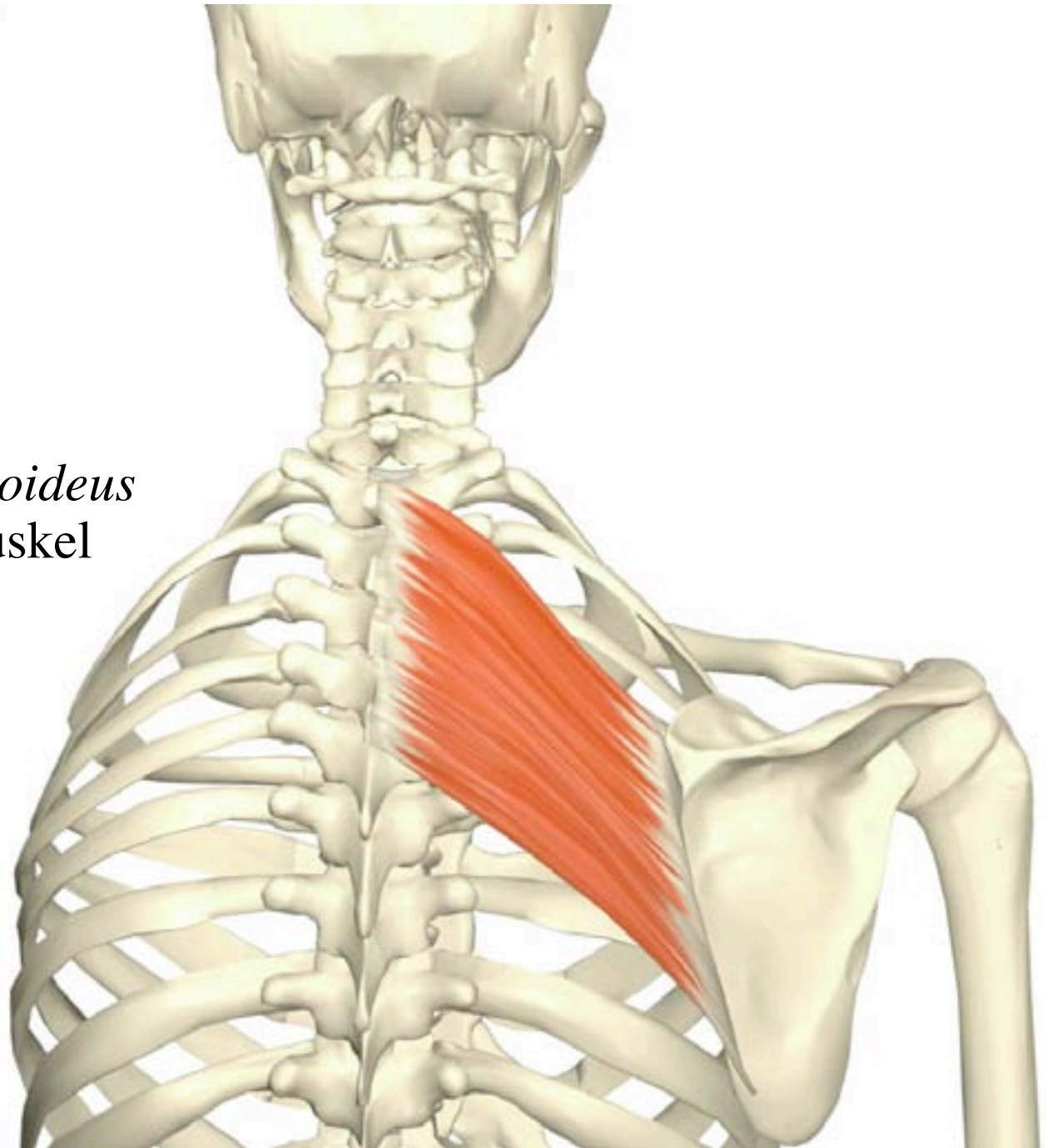

- *M. biceps brachii*  
Zweiköpfiger Armmuskel



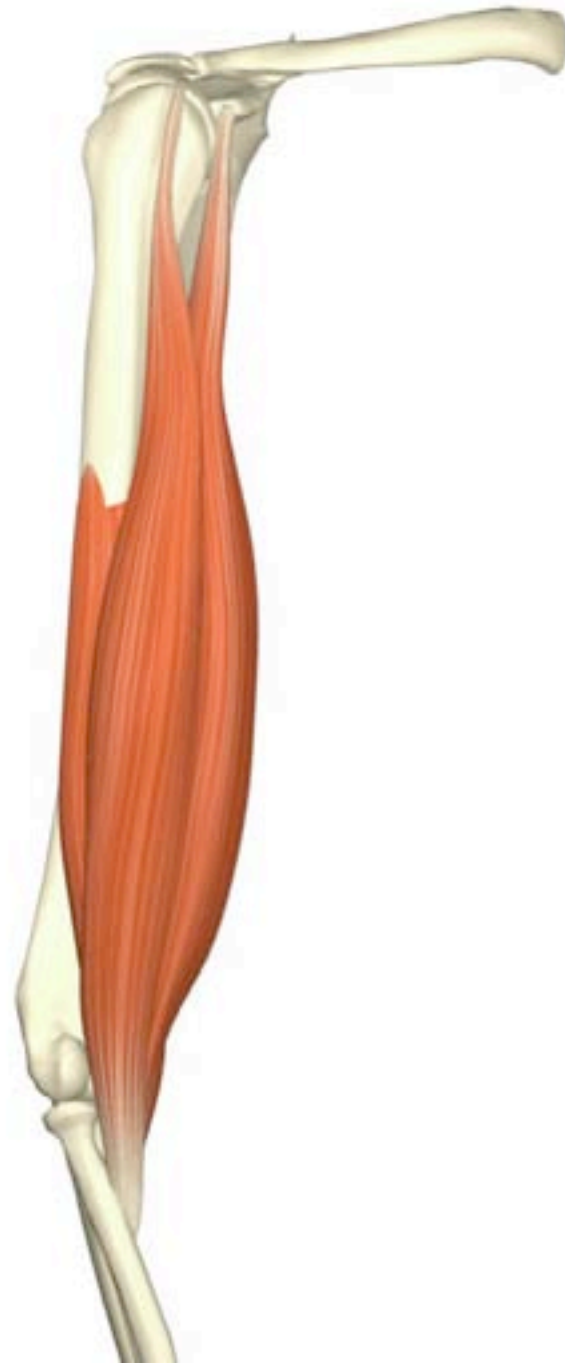

- *M. brachialis*  
Armmuskel



- *M. triceps brachii*  
Dreiköpfiger Armmuskel



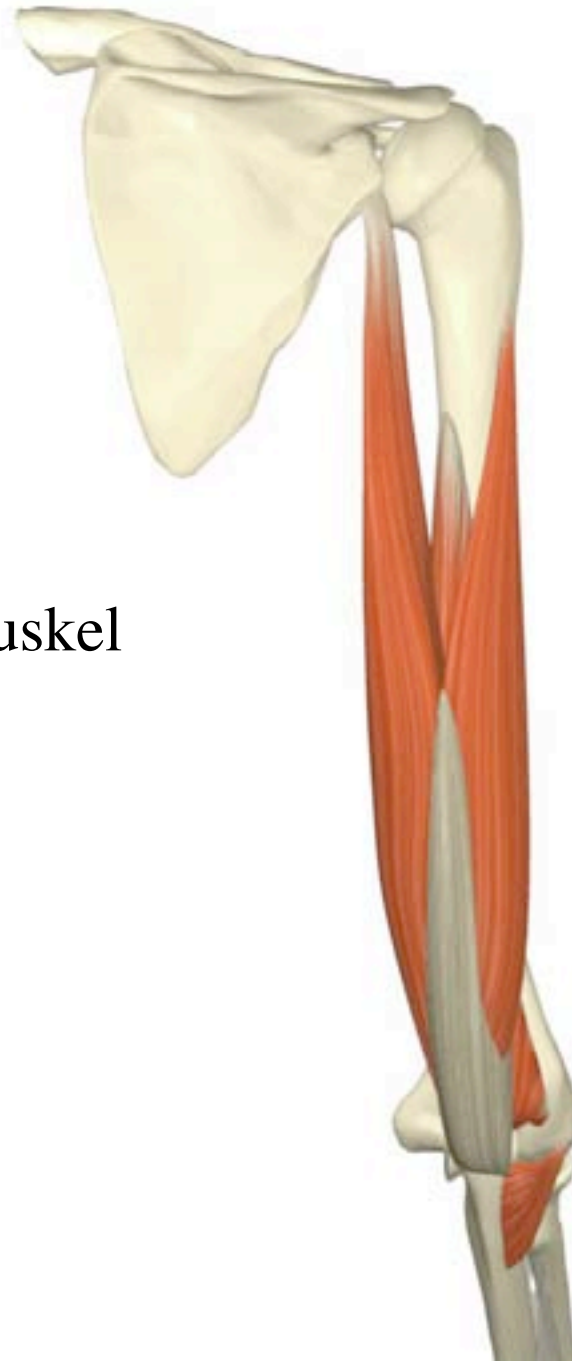

- *Fingerflexoren, Stratum superficiale*  
Fingerbeuger, oberflächliche Schicht



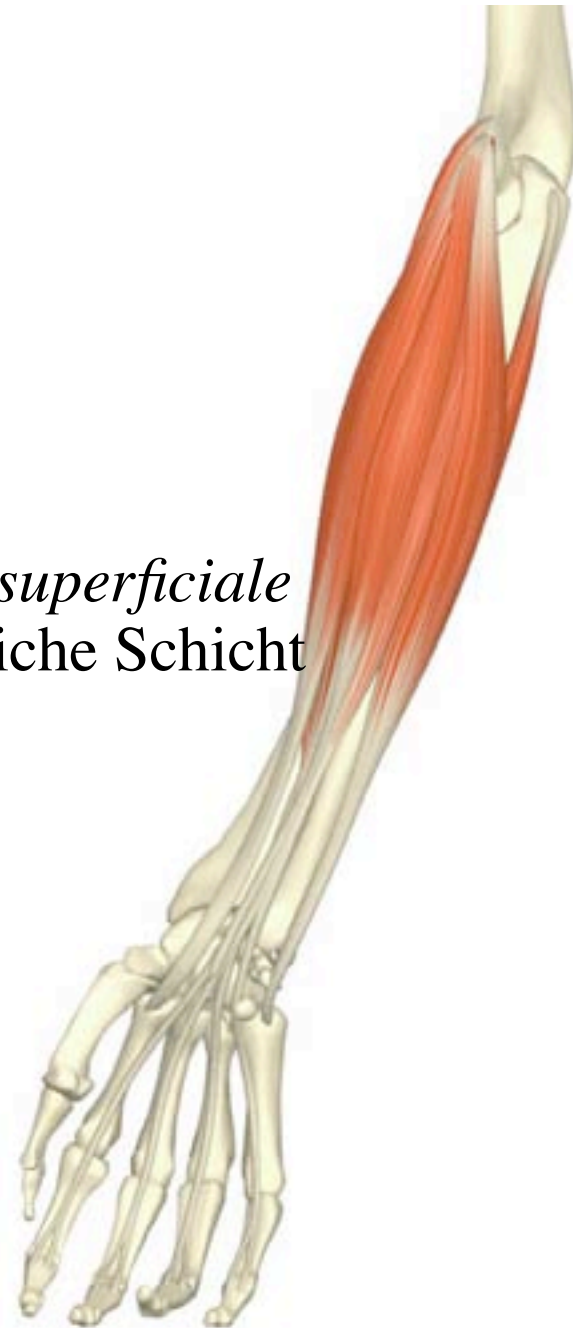

- *Fingerextensoren I*  
Fingerstrecker I



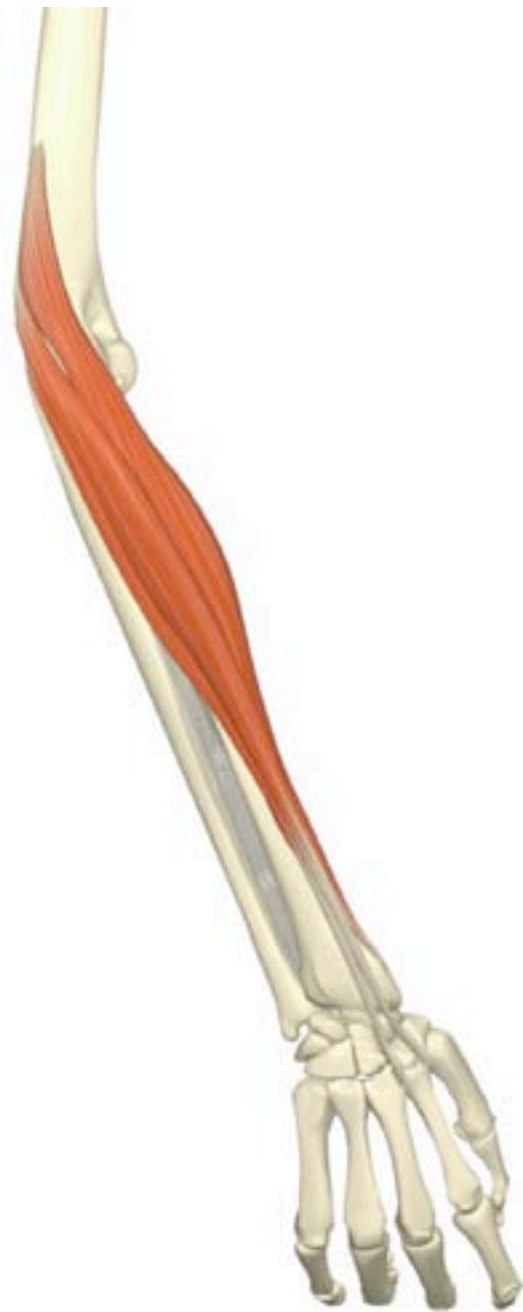

- *Fingerextensoren II-V*  
Fingerstrecker II-V



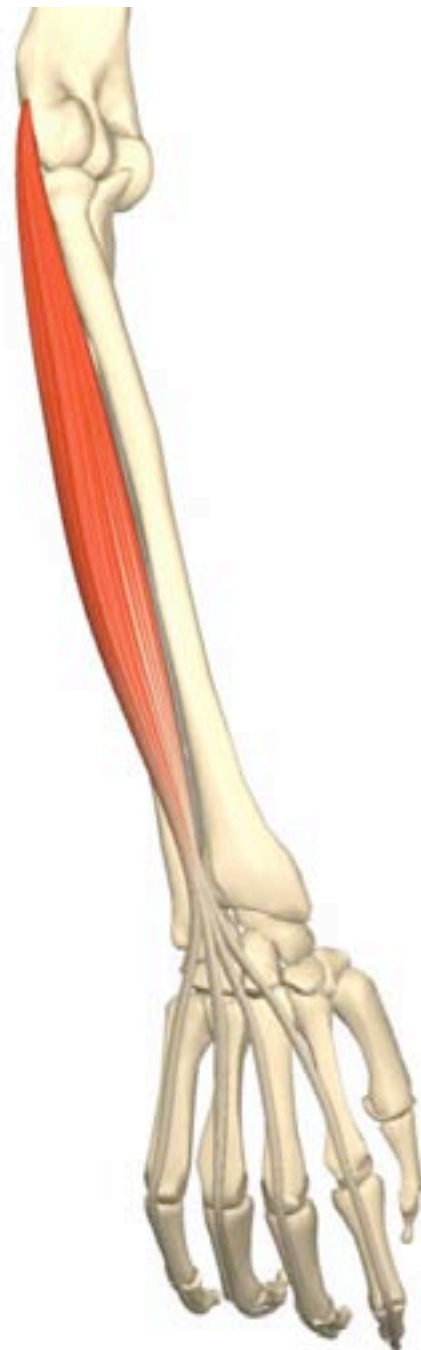

- *Hypothenar (Mm. digiti minimi)*  
Kleinfingerballen

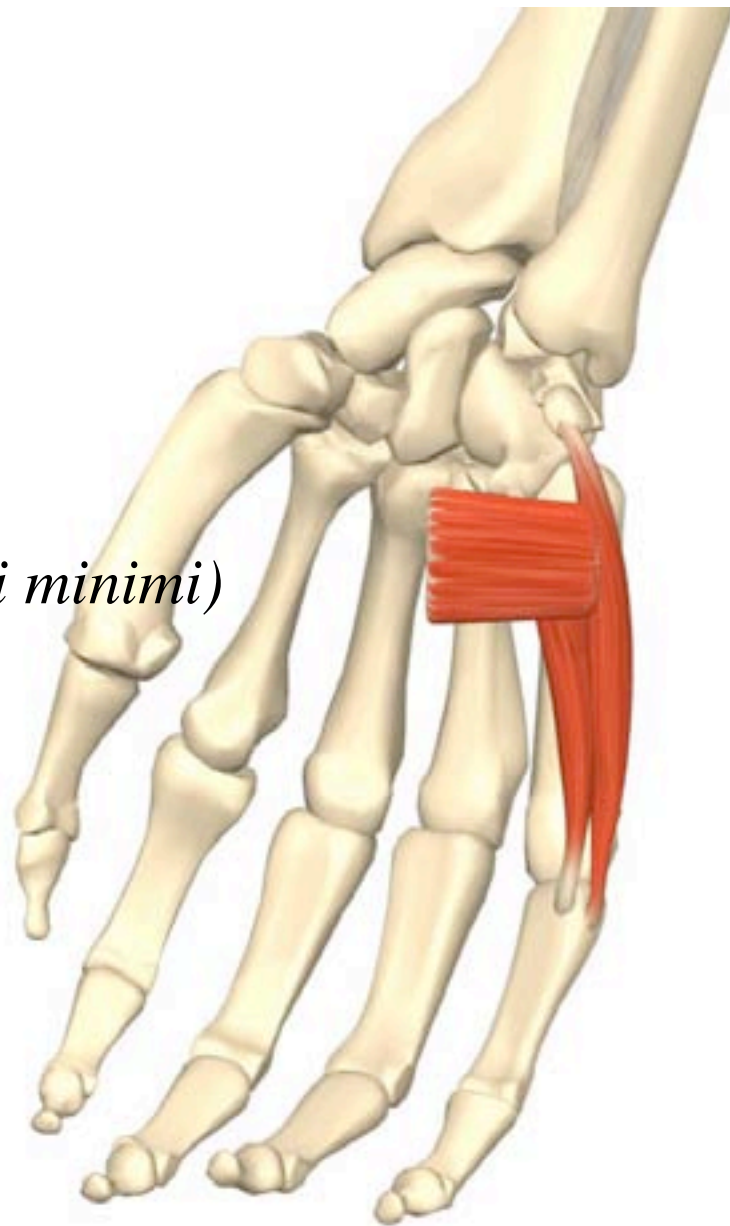

- *Thenar (Mm. Pollicis)*  
Daumenballen

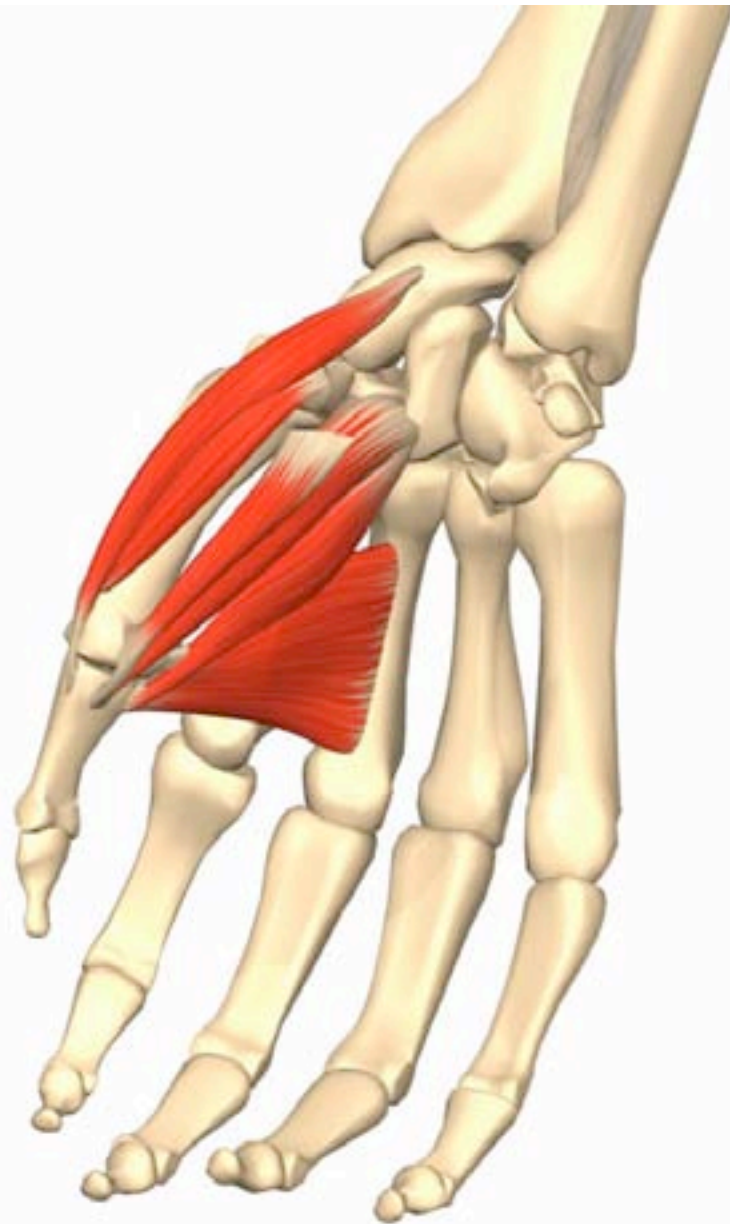

- *Mm. metacarpales*  
Mittelhandmuskeln



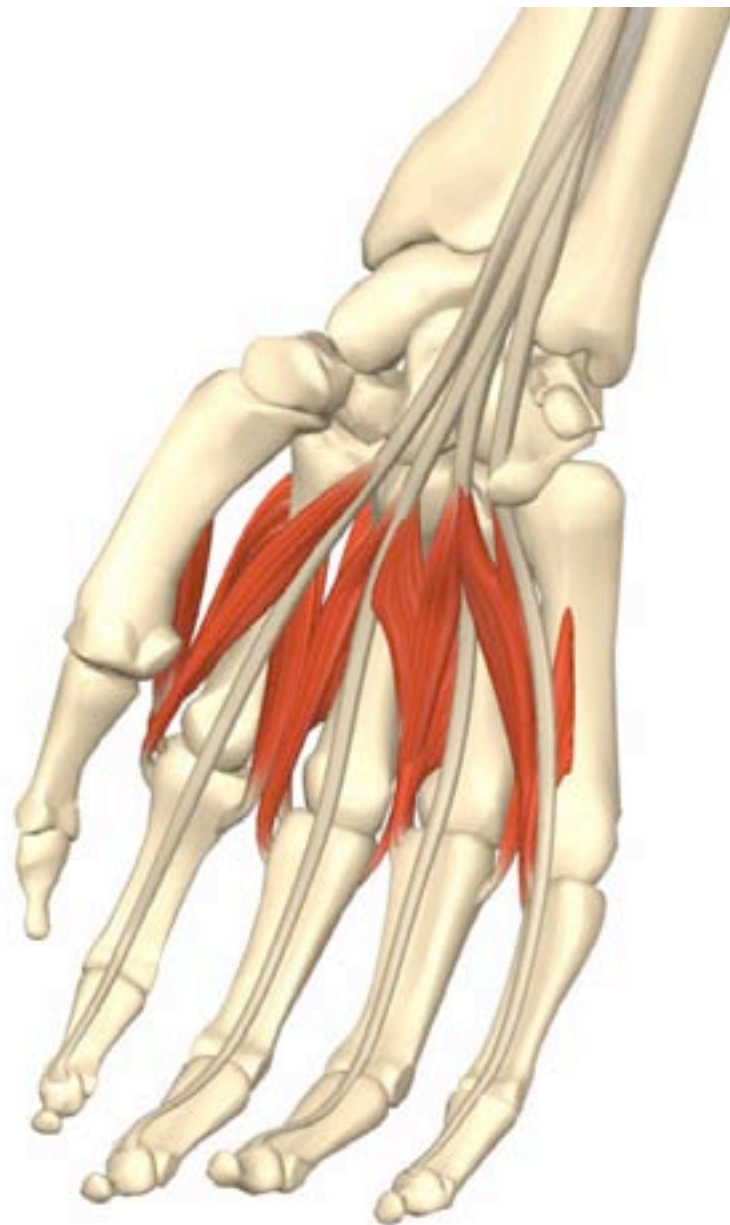

- *M. iliopsoas (M. iliacus)*  
Hüftbeuger



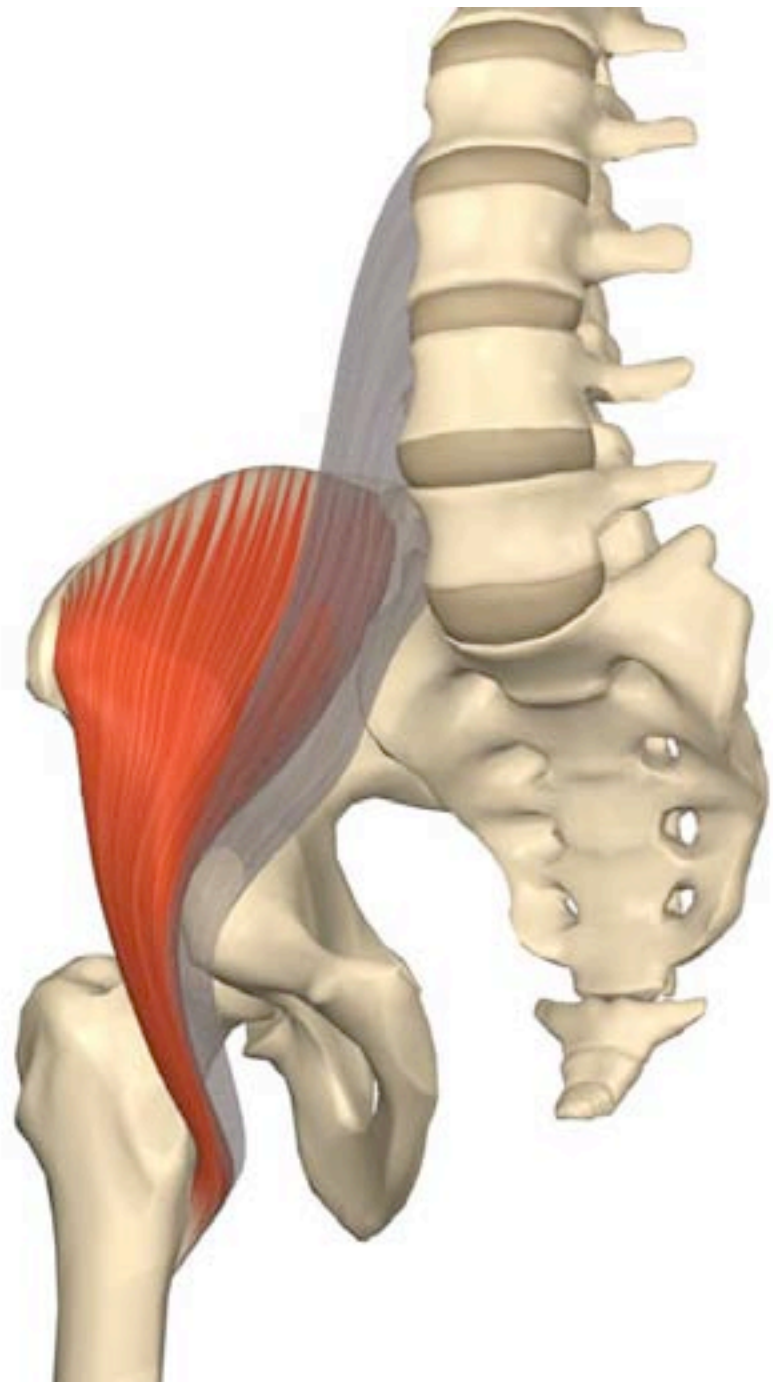

- *M. iliacus* (*M. psoaris major*)  
Großer Lendenmuskel



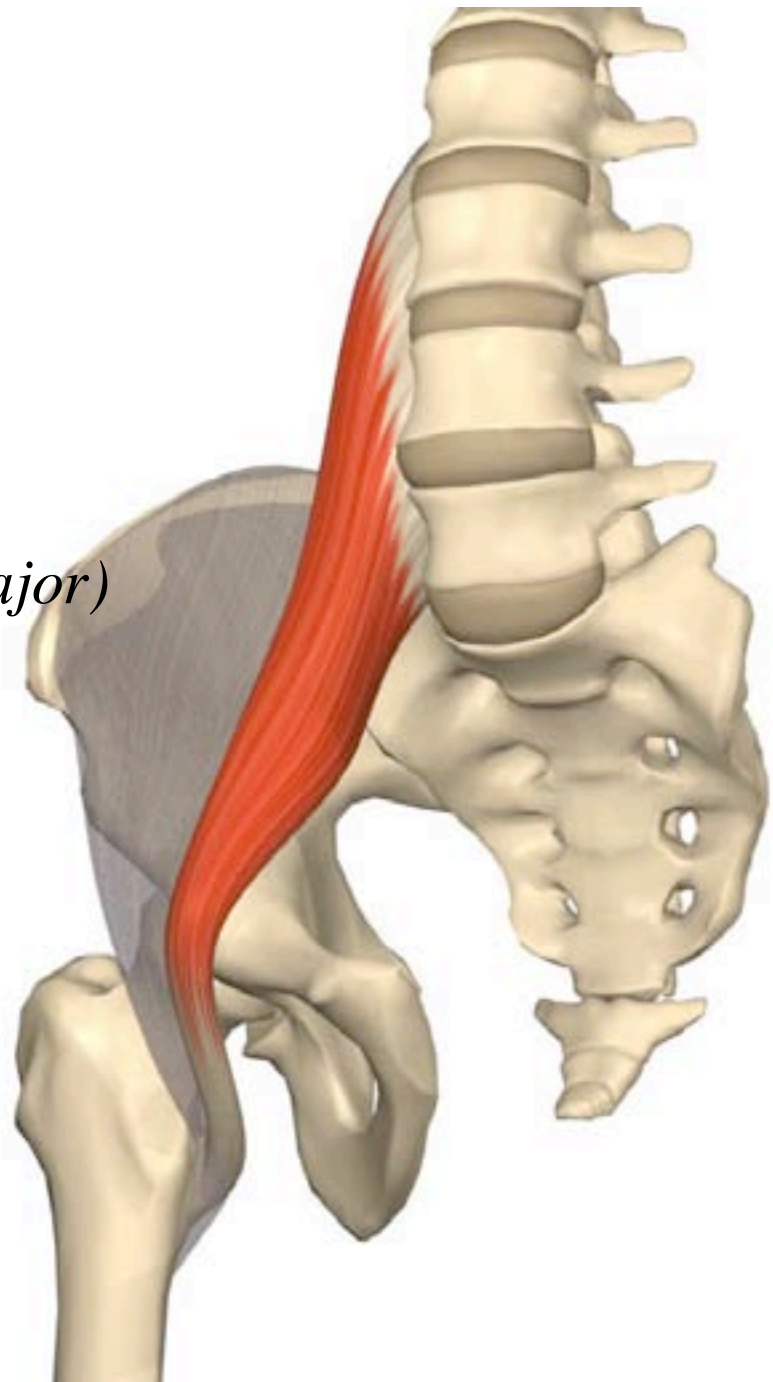

- *M. gluteus maximus*  
Größter Gesäßmuskel



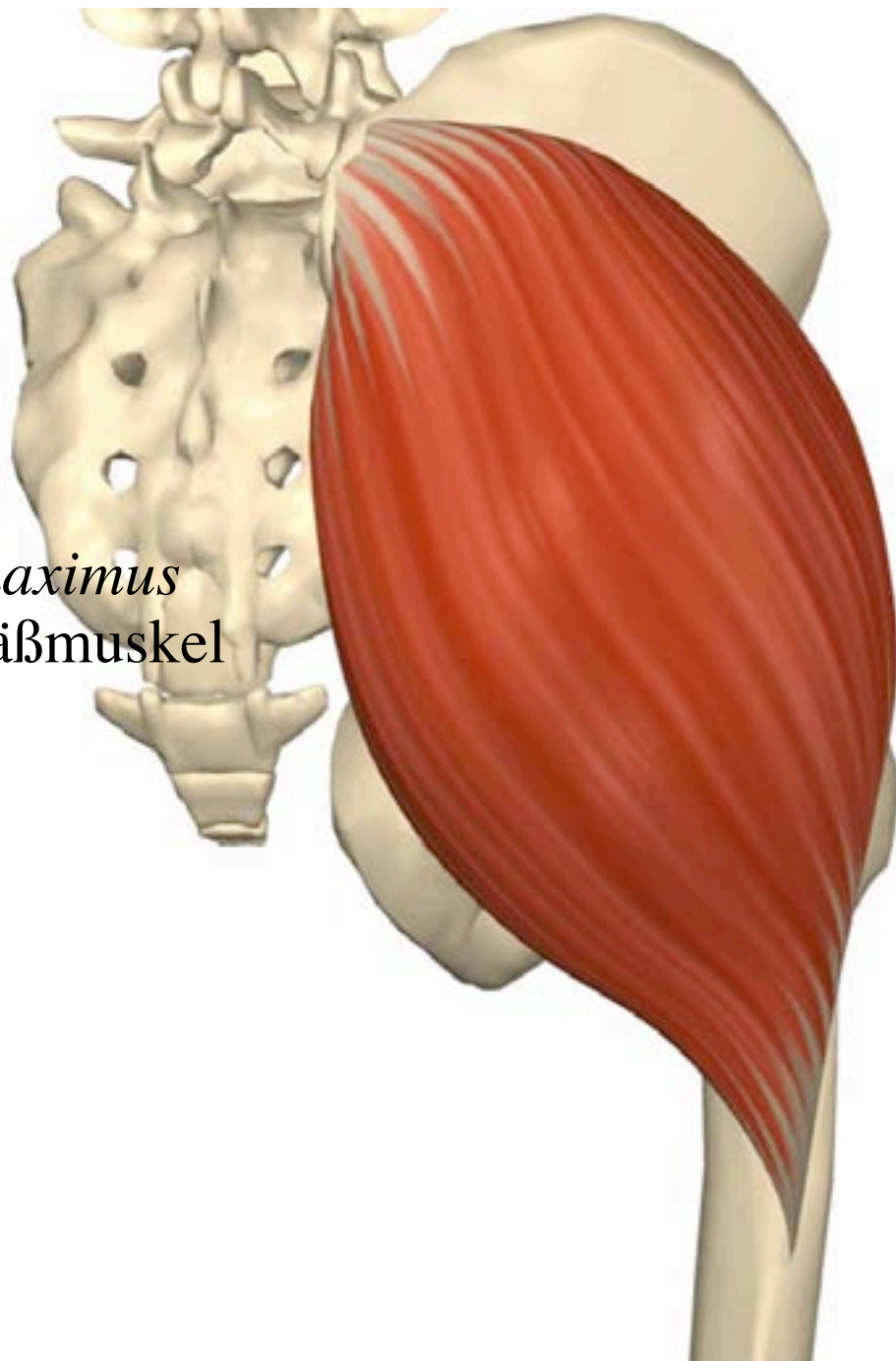

- *M. gluteus medius*  
Mittlerer Gesäßmuskel



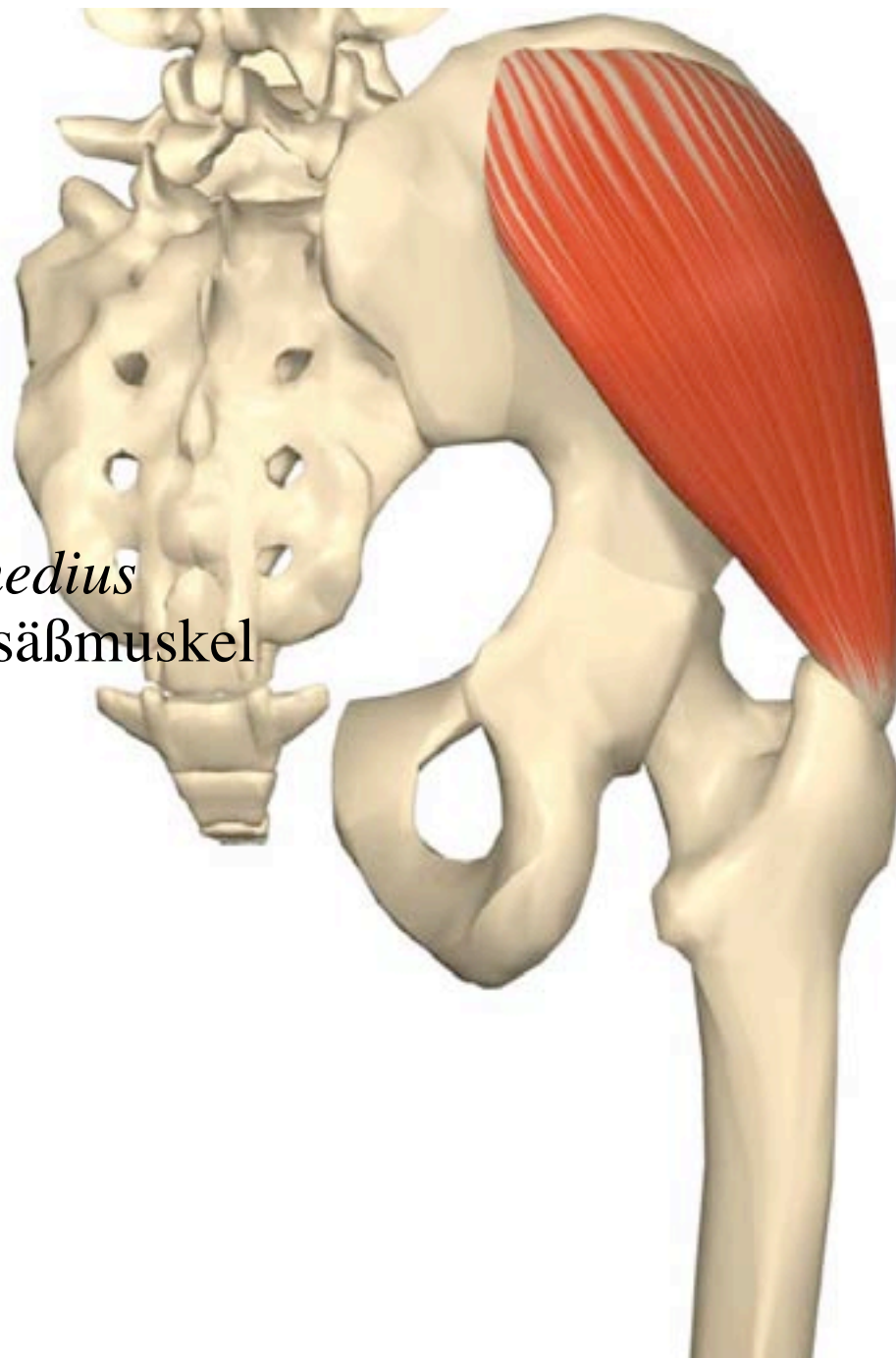

- *M. gluteus minimus*  
Kleinsten Gesäßmuskel



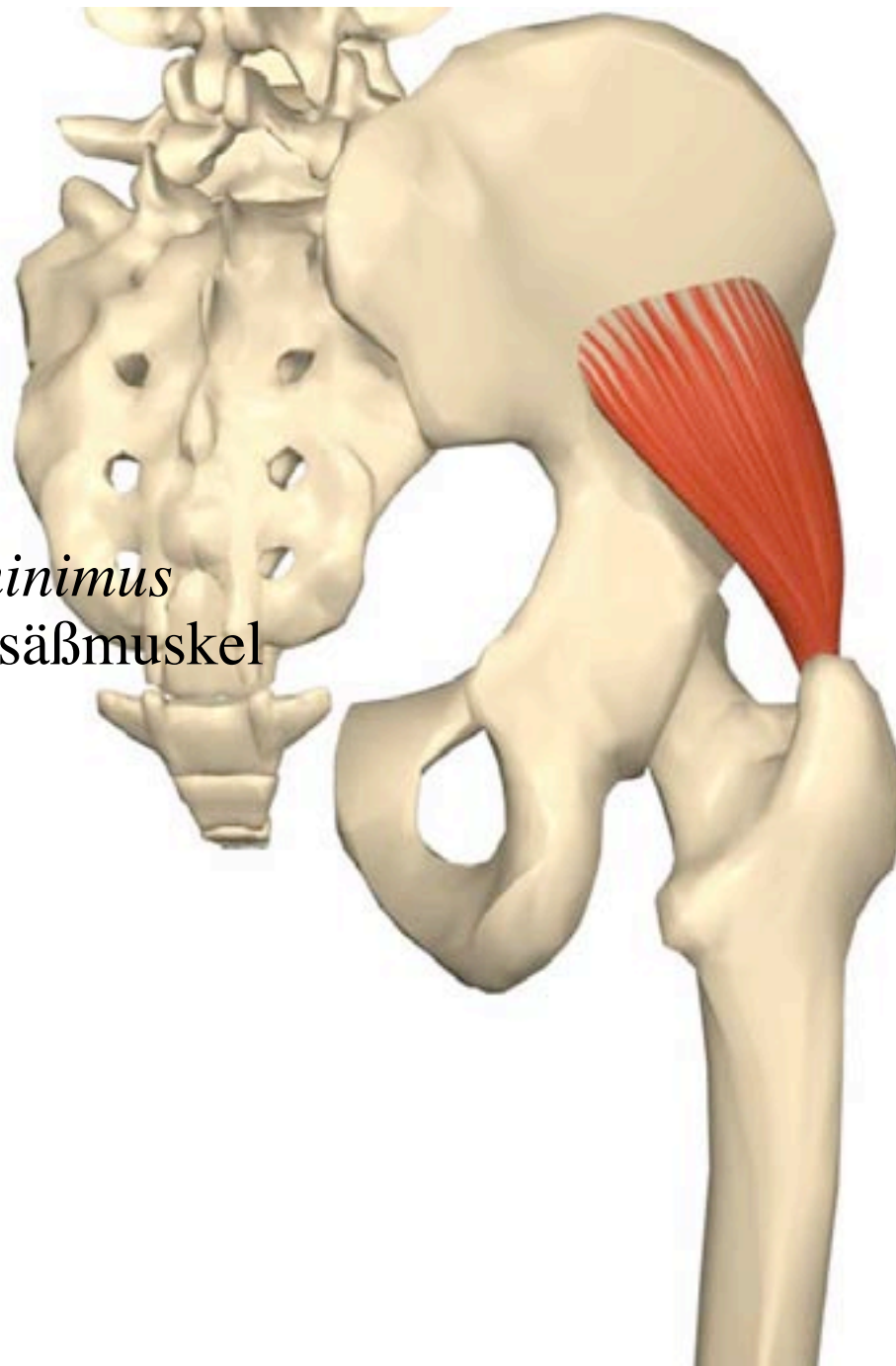

- *M. sartorius*  
Schneidermuskel



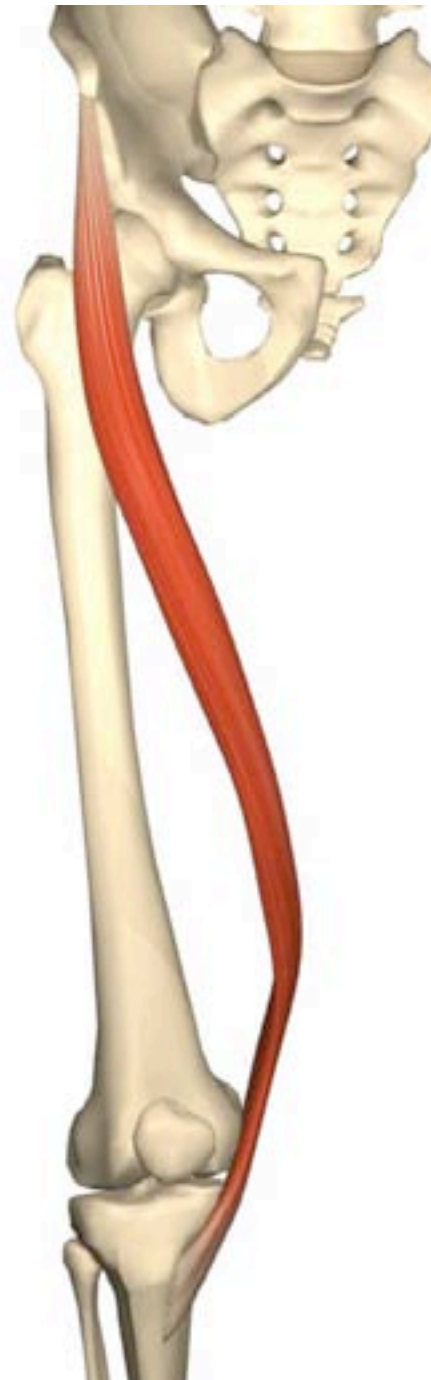

- *M. adductor longus, magnus, brevis*  
Adduktorengruppe

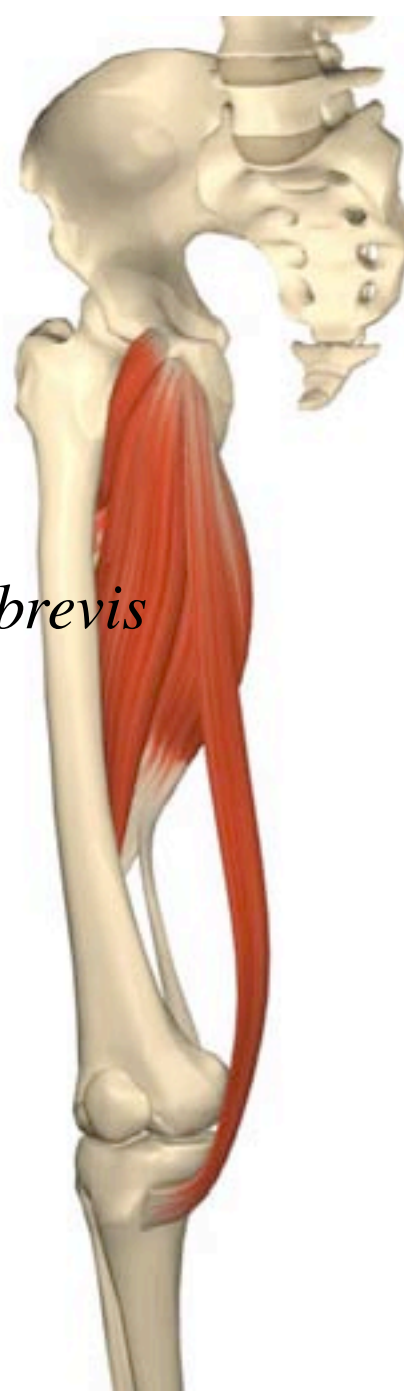

- *M. quadriceps femoris*  
Vierköpfiger Strecker



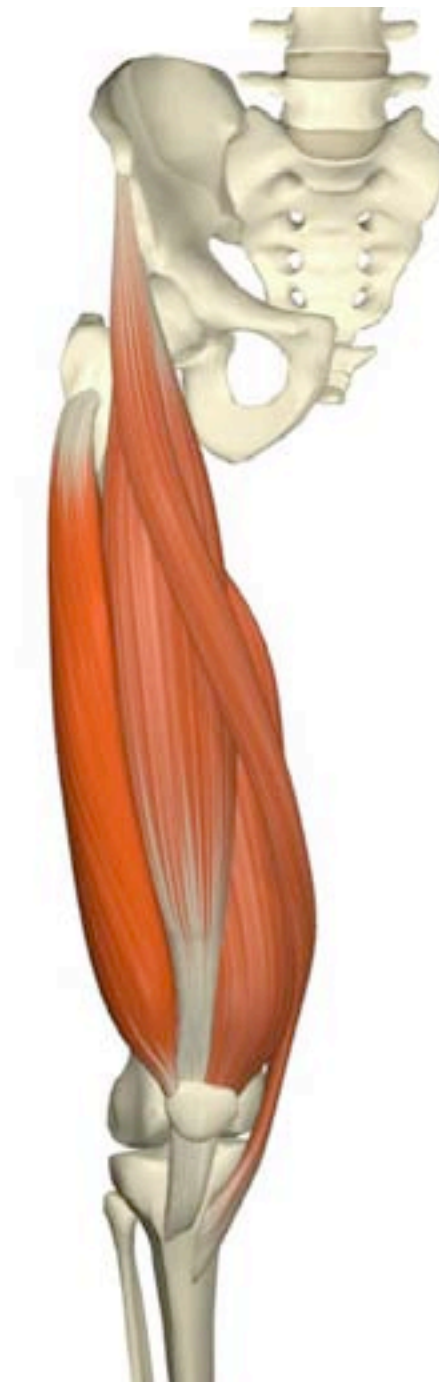

- *M. biceps femoris*, *M. semimembranosus*, *M. semitendinosus*  
Ischiocrurale Muskulatur



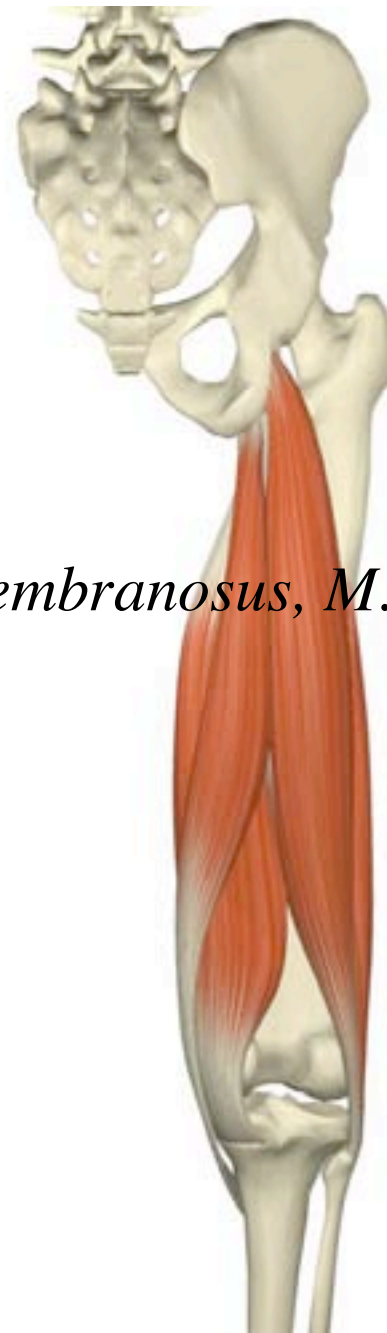

- *M. gastrocnemius*  
Zwillingsmuskel



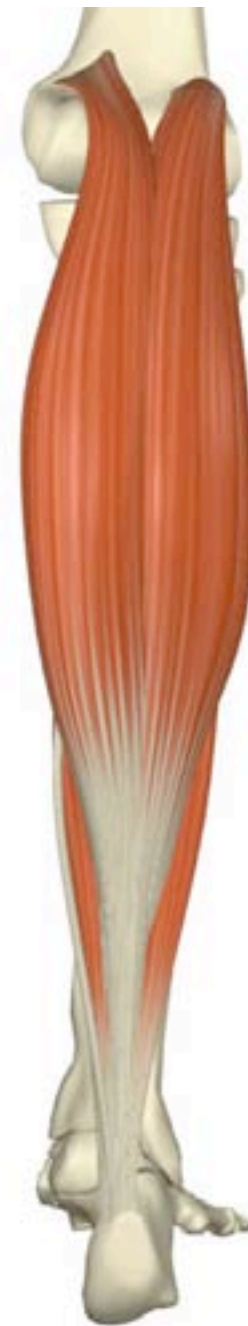

- *M. soleus*  
Schollenmuskel



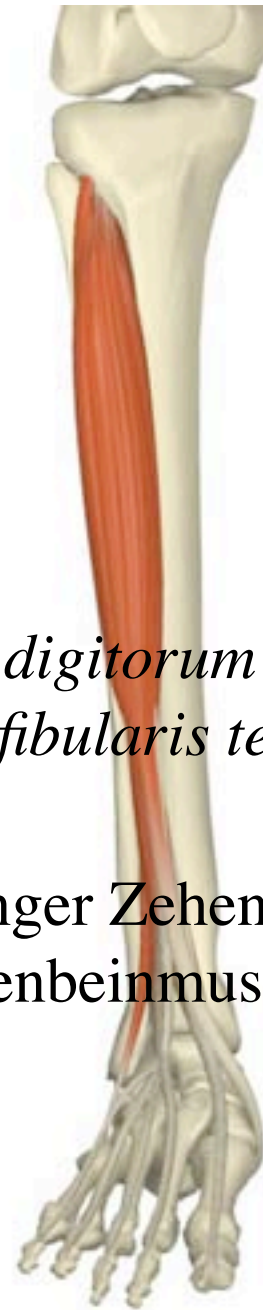

- *Mm. anteriores cruri*  
*M. tibialis anterior, M. extensor digitorum longus*  
*M. extensor hallucis longus, M. fibularis tertius*
- Vordere Unterschenkelmuskel  
Vorderer Schienbeinmuskel, Langer Zehenstrecker  
Großzehenstrecker, Dritter Wadenbeinmuskel

- *M. tibialis posterior*  
Hinterer Schienbeinmuskel



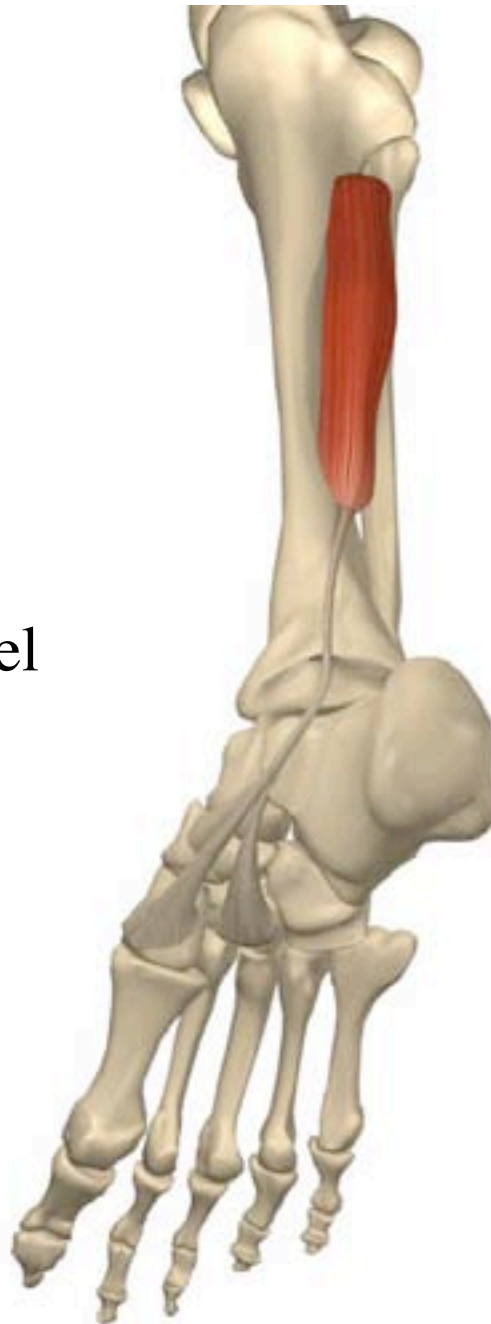

- *M. flexor digitorum brevis*  
Kurzer Zehenbeuger

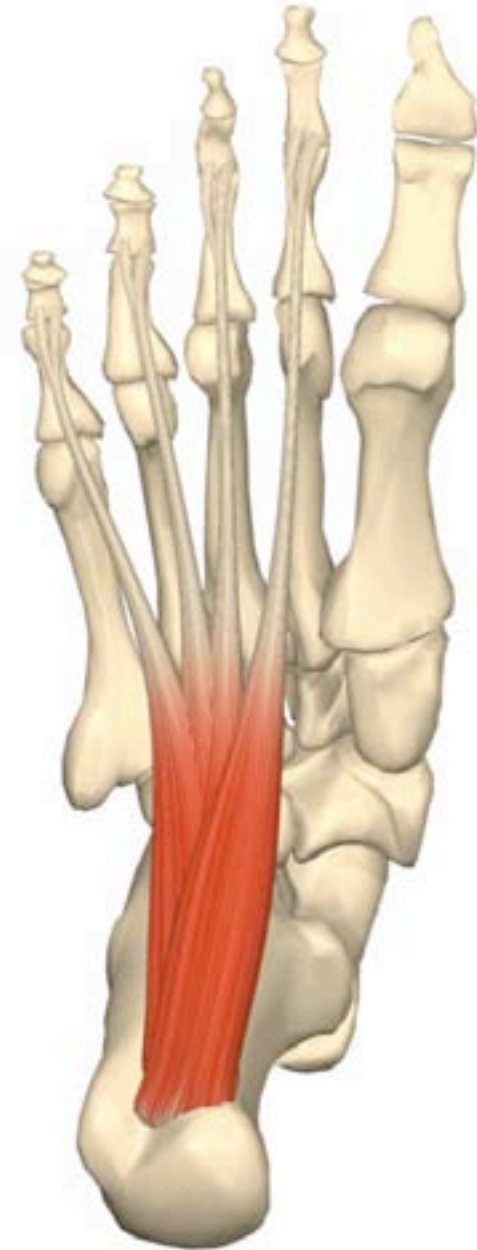

- *M. interossei dorsales*  
Zwischenknochenmuskeln Fußrücken





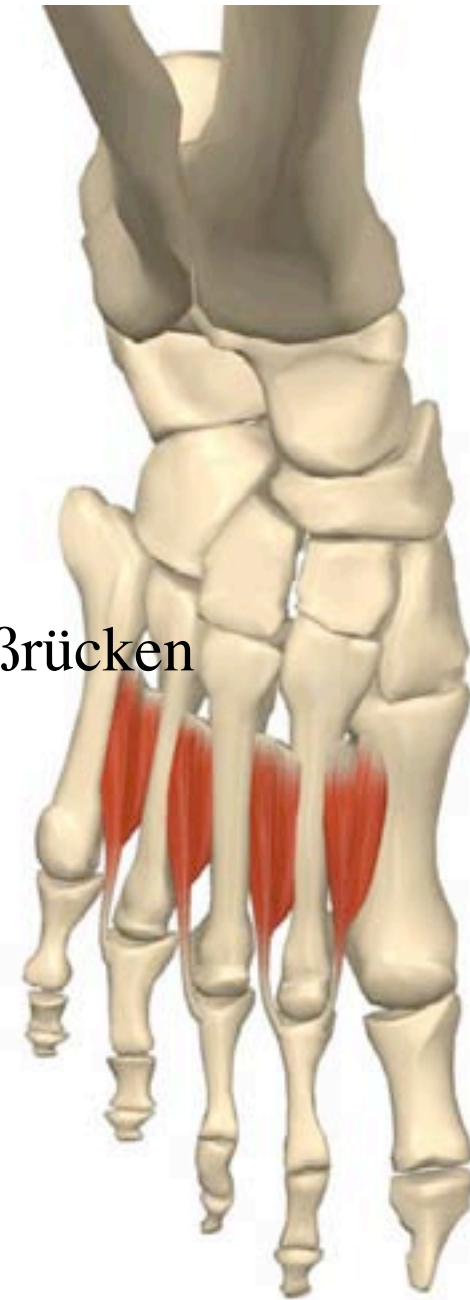

- *M. masseter*  
Kaumuskel



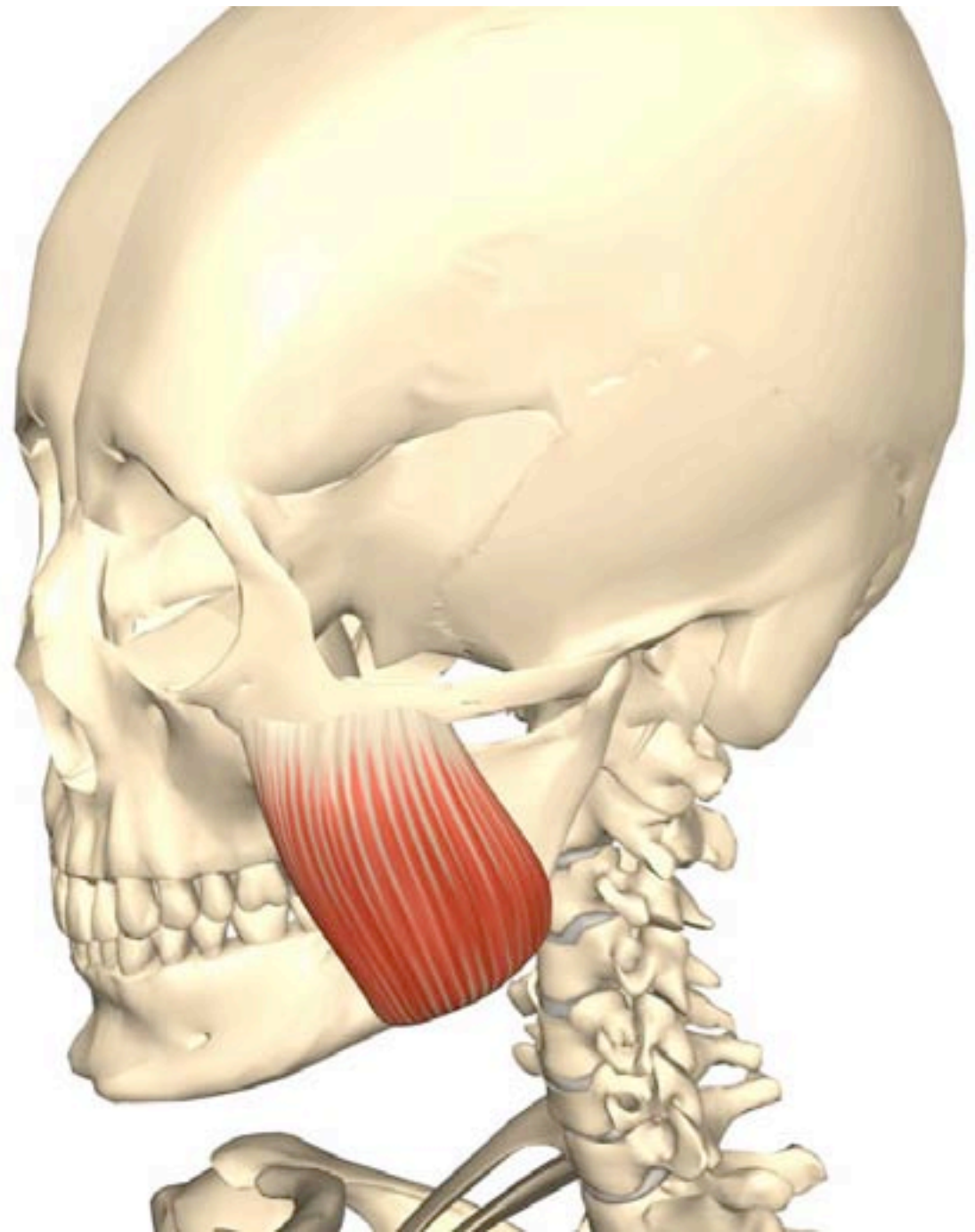

- *Platysma*  
Platysma



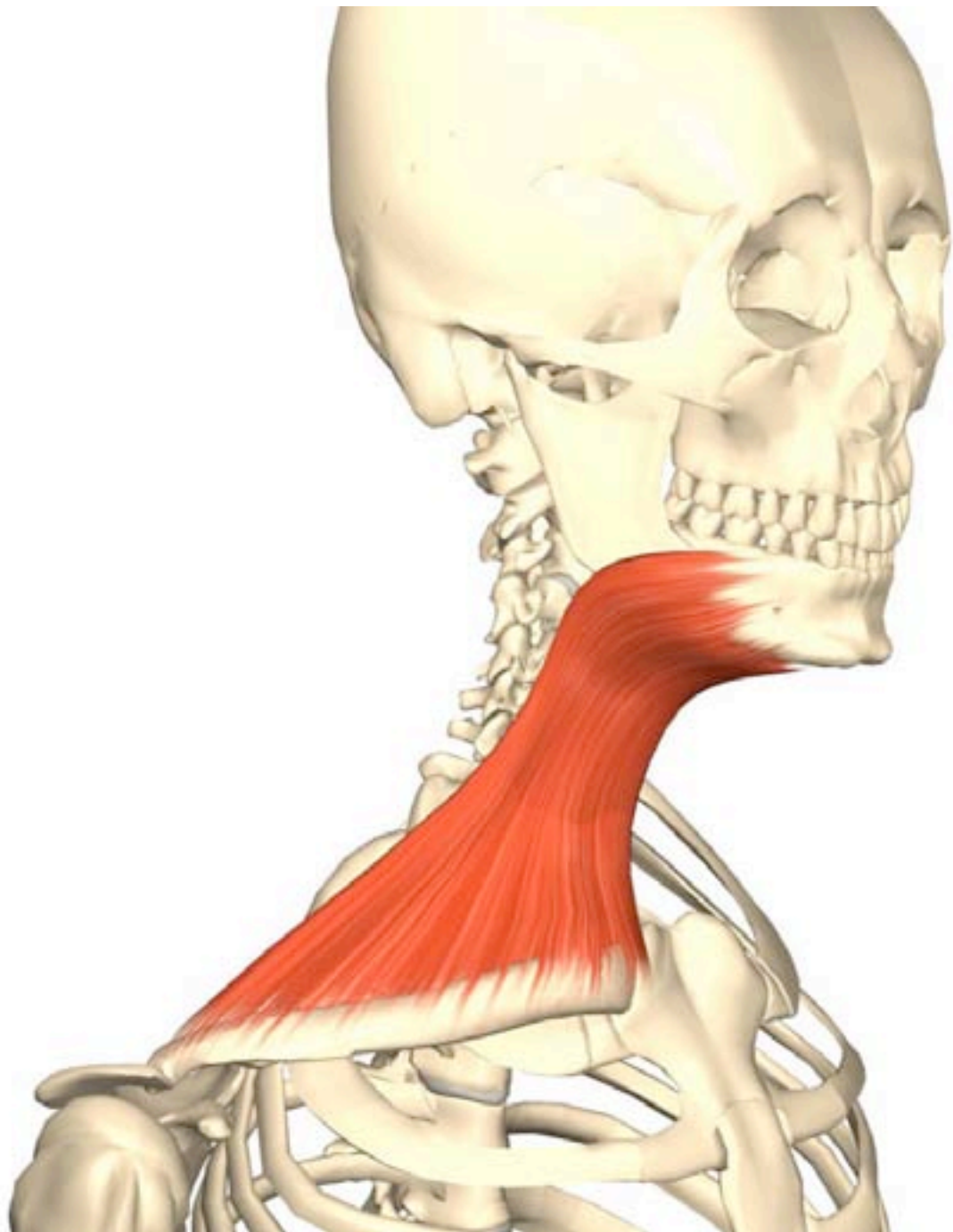

- *M. orbicularis oculi*, *M. procerus*, *M. depressor supercillii*  
Runder Augenmuskel, Schlanker Nasenmuskel,  
Augenbrauenmuskeln



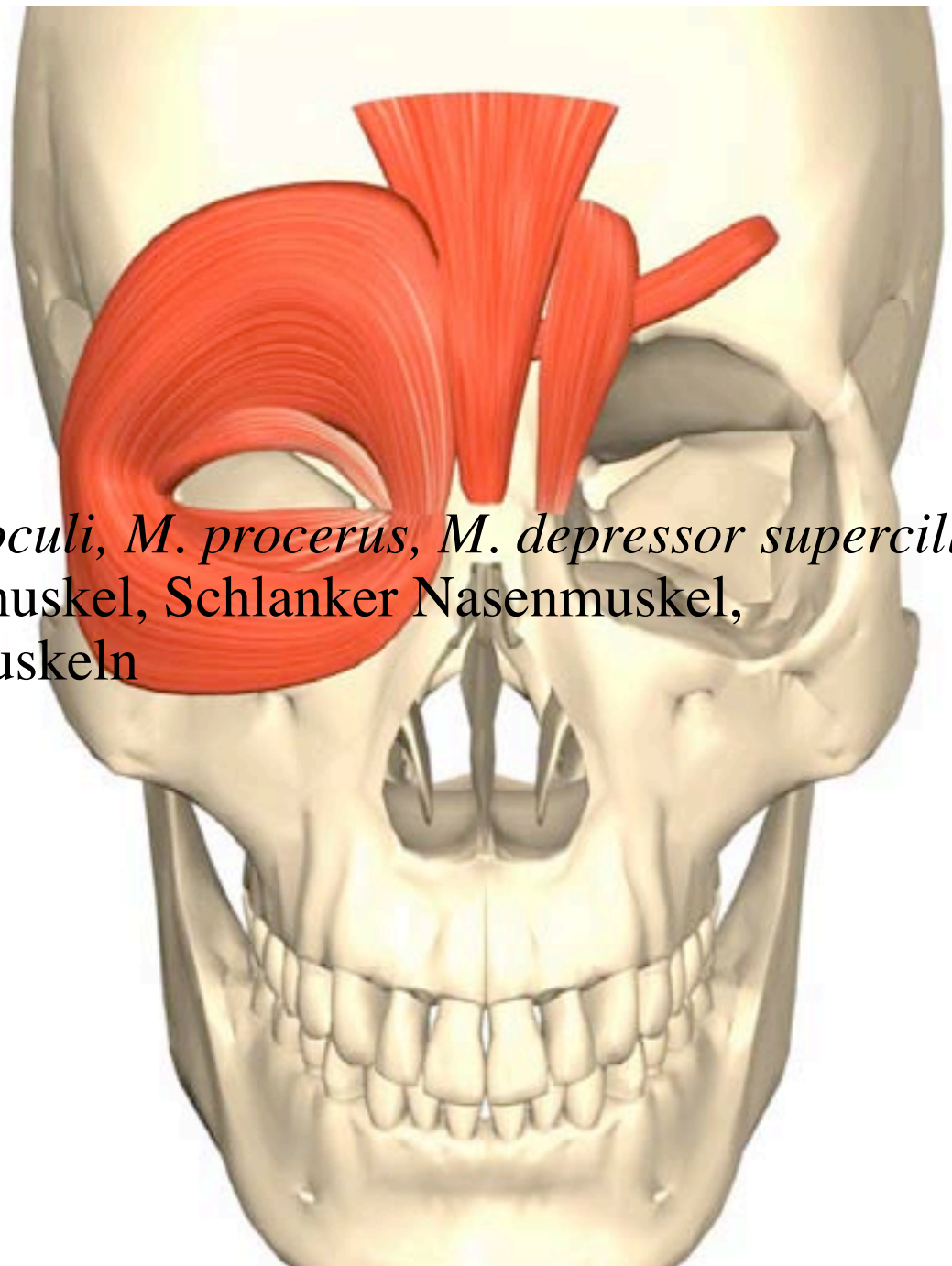

- Mm. oris  
*M. orbicularis oris*  
*M. risorius*  
*M. depressor anguli oris...*
- Mimische Muskulatur  
Ringmuskel des Mundes  
Lachmuskel



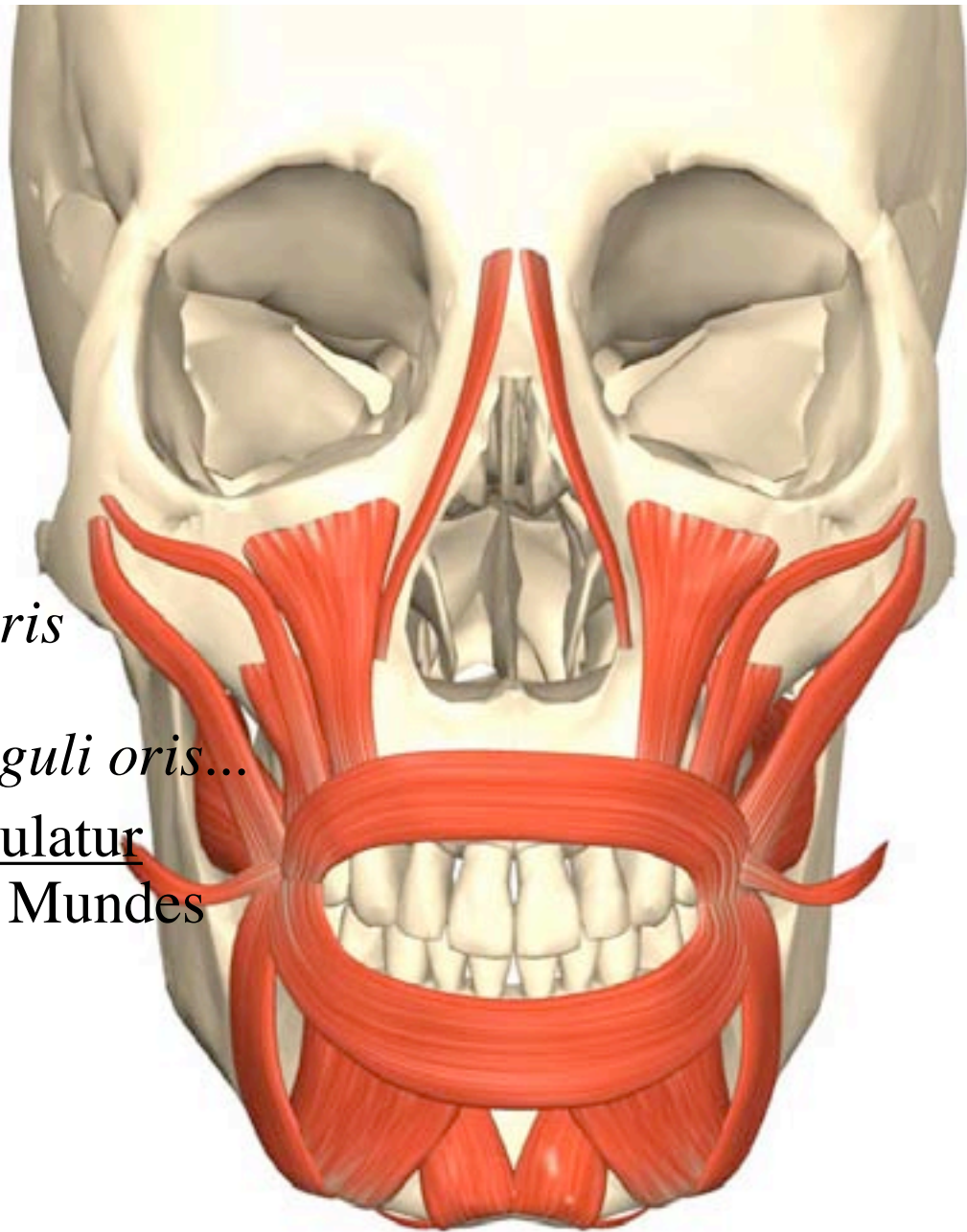

- *M. temporalis*  
Schläfenmuskel



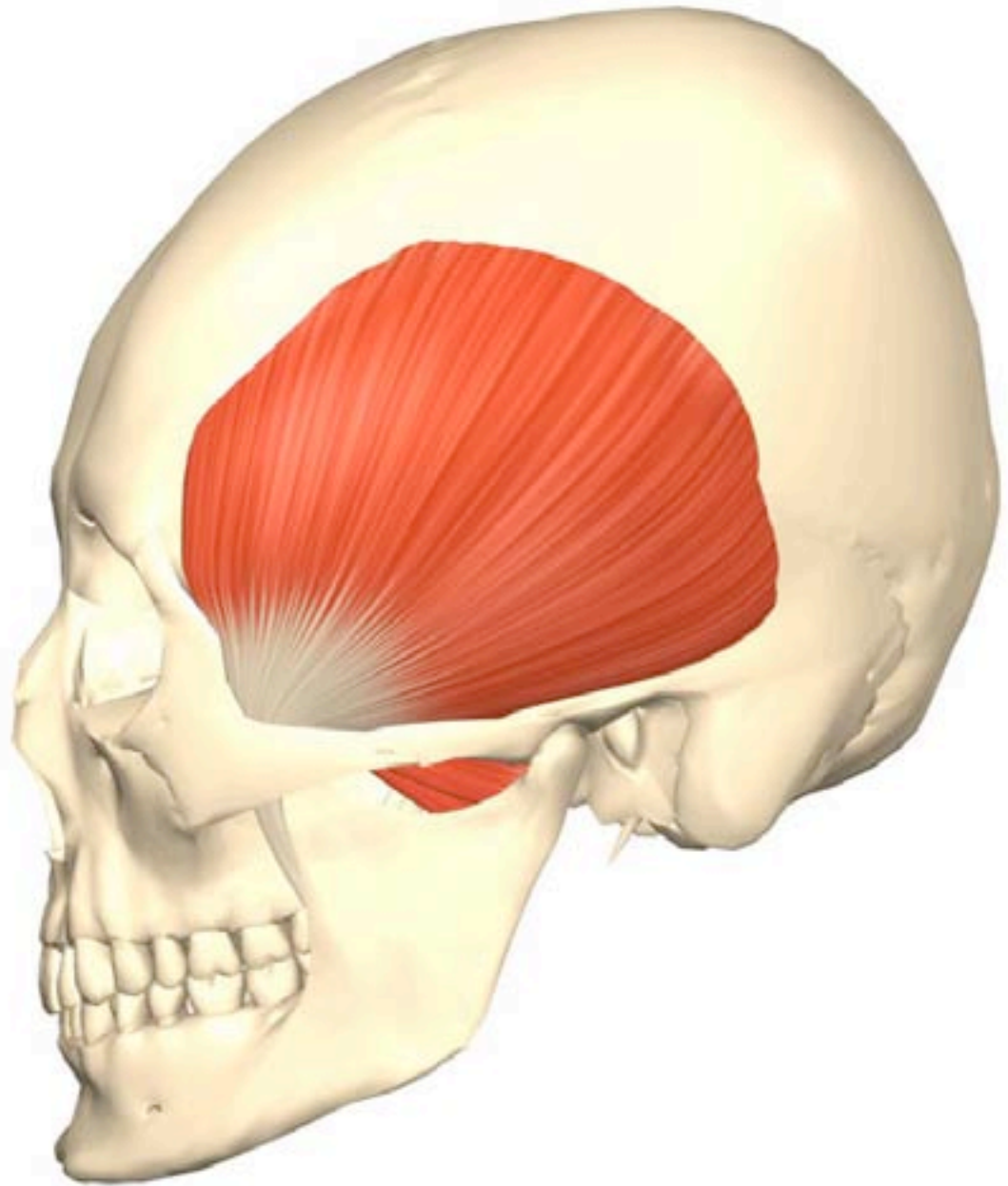

- *M. rectus lateralis, M. obliquus superior*  
Augenmuskel



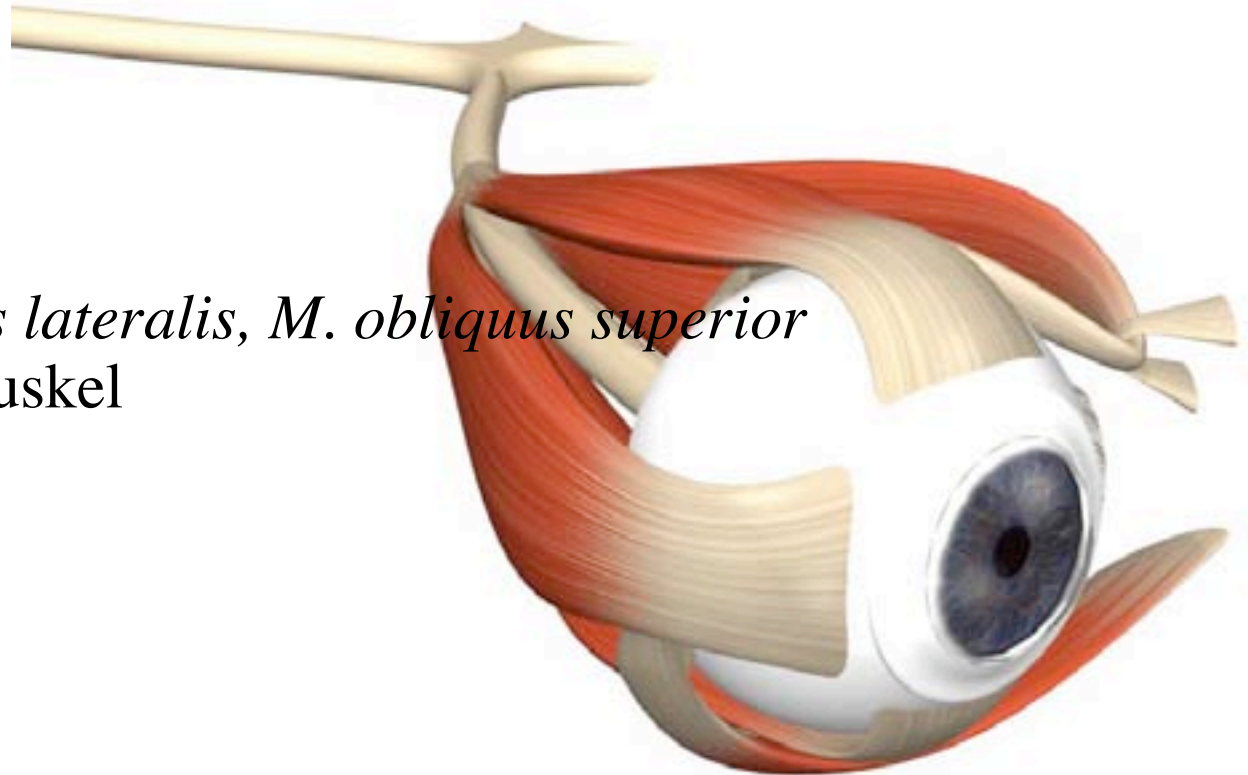

- *M. sternocleidomastoideus*  
Kopfnicker

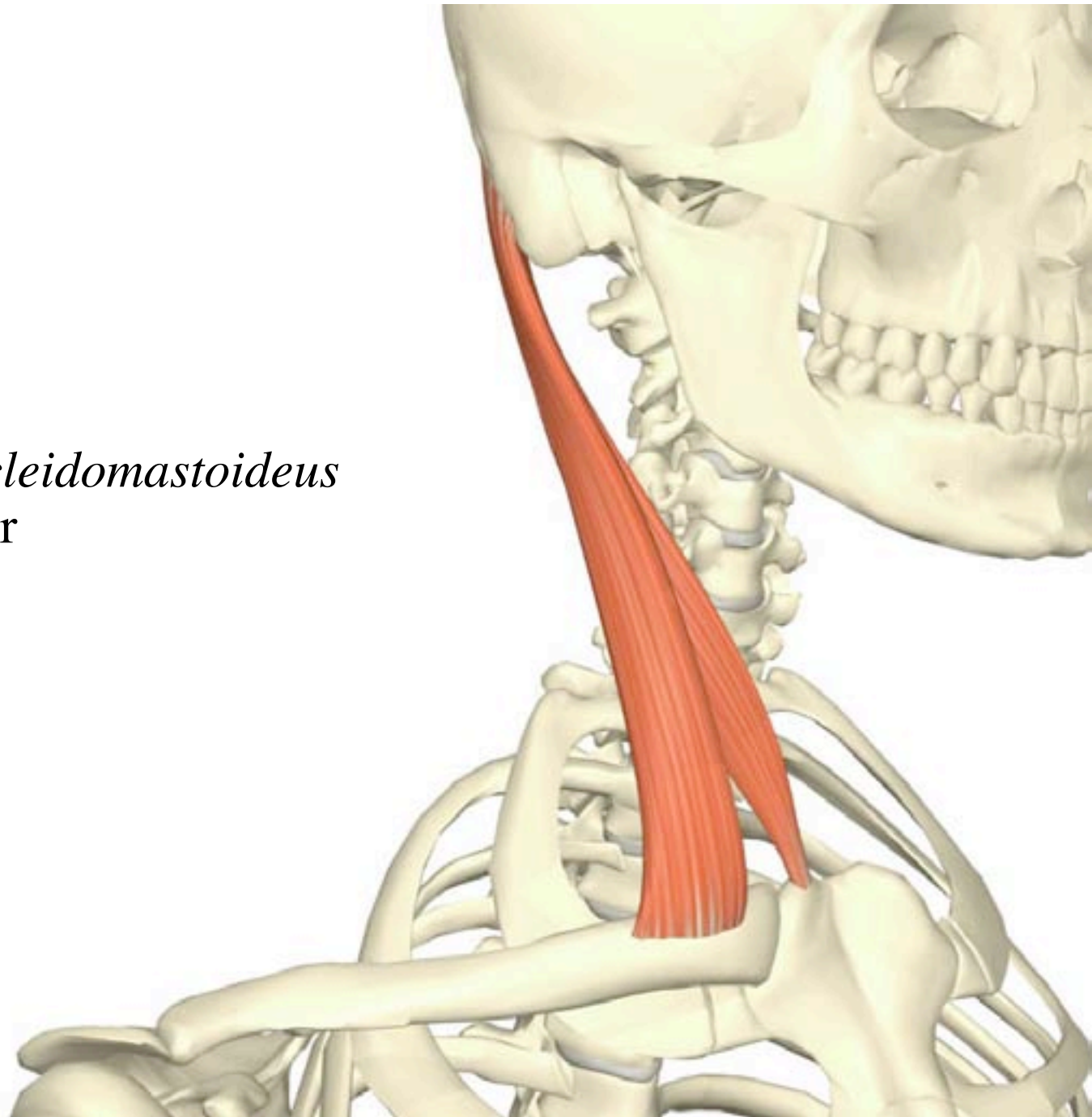

- *M. trapezius*  
Kapuzenmuskel

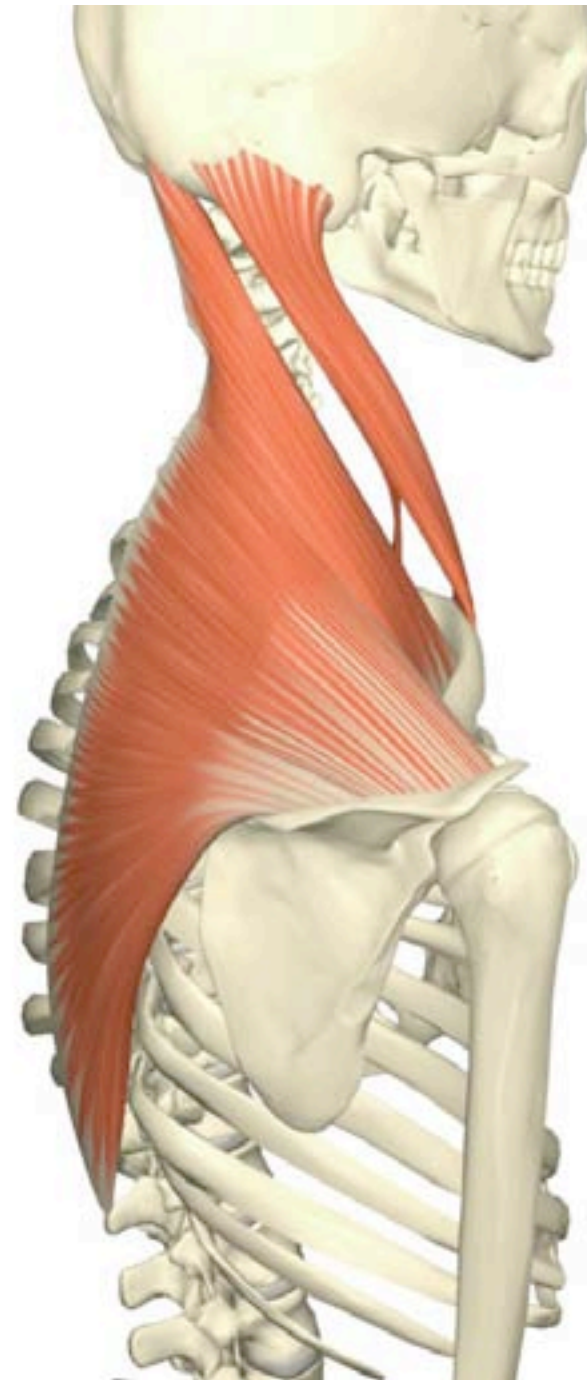

- *M. latissimus dorsi*  
Breitester Rückenmuskel



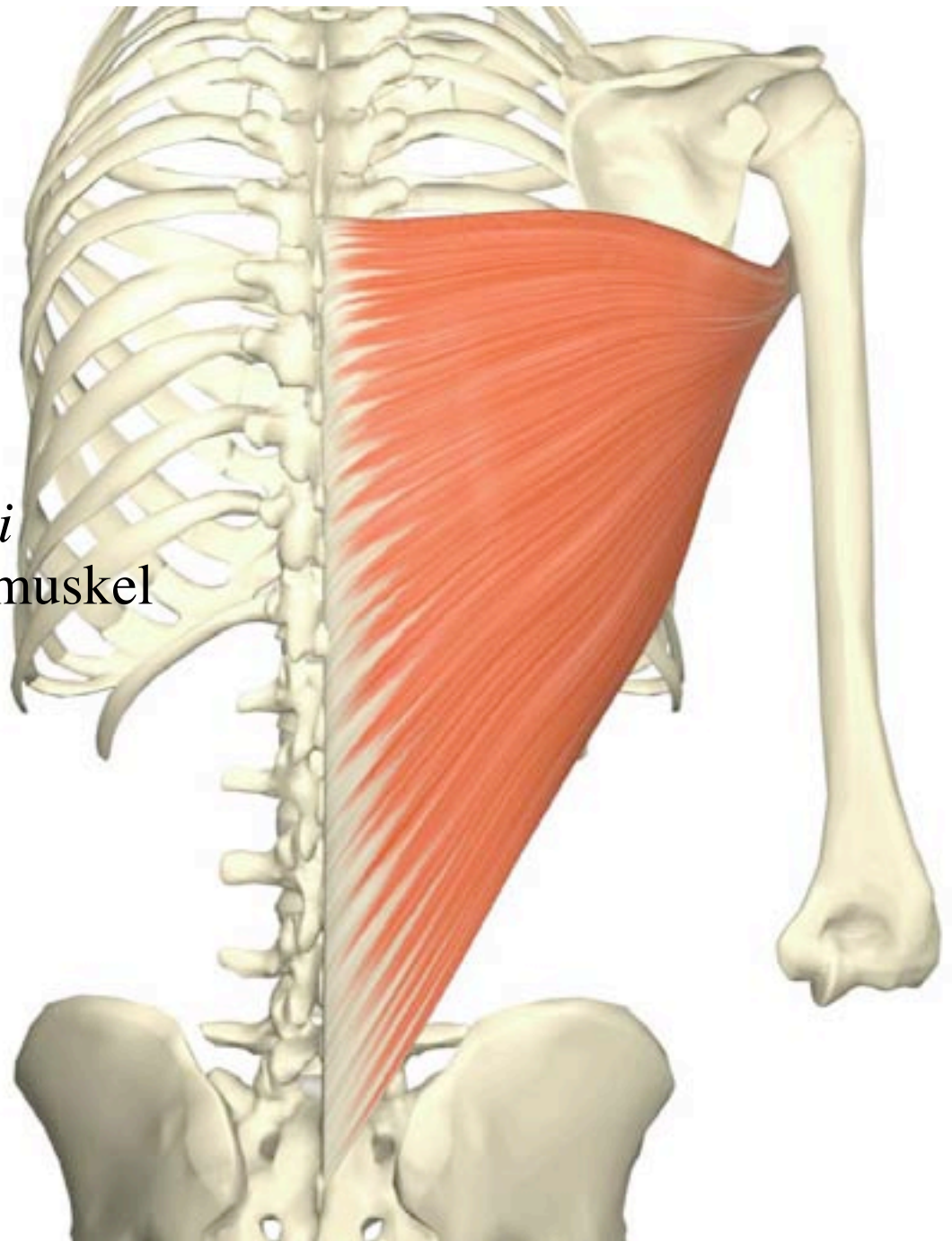

- *M. intercostales*  
Zwischenrippenmuskel



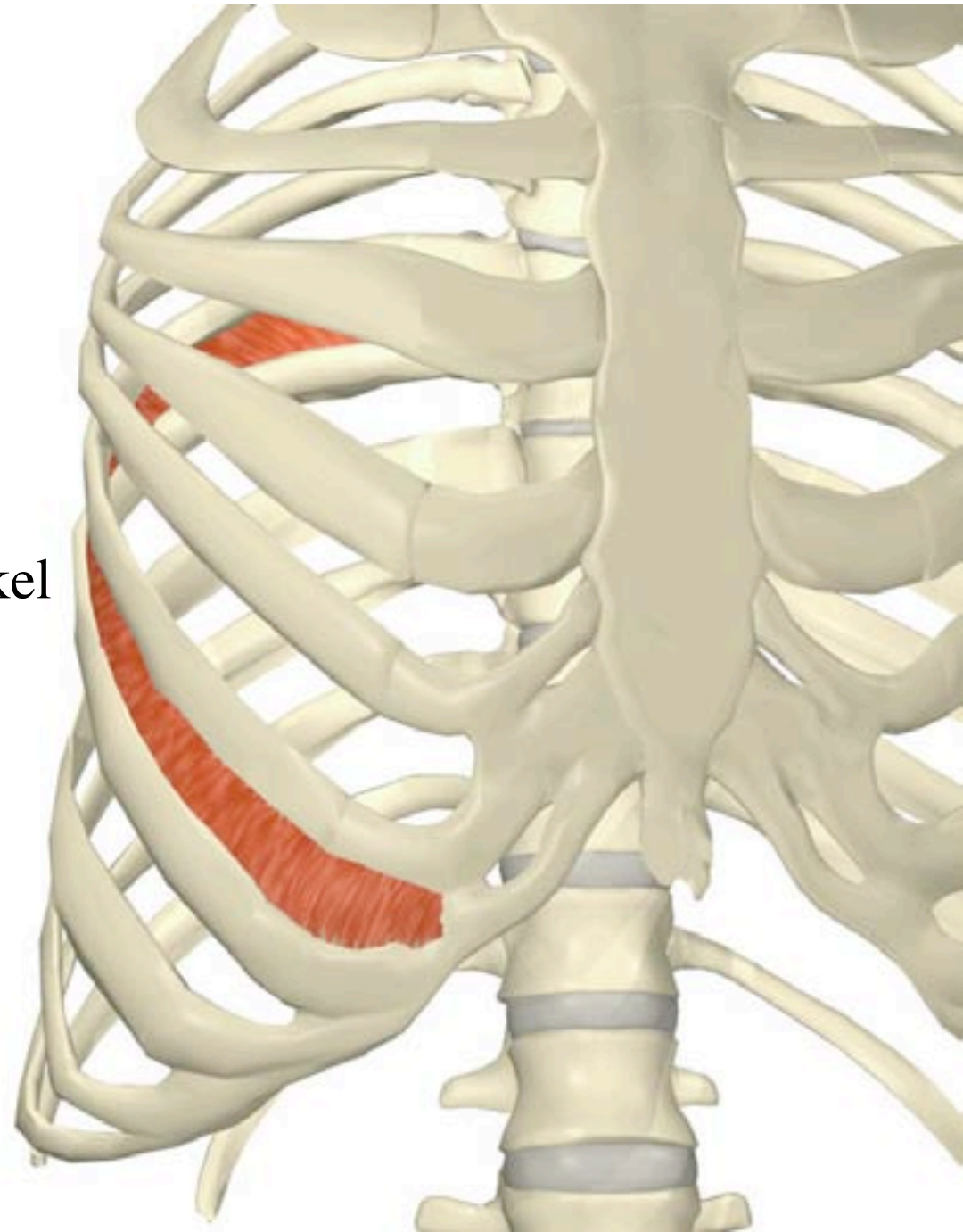

- *Diaphragma*  
Zwerchfell



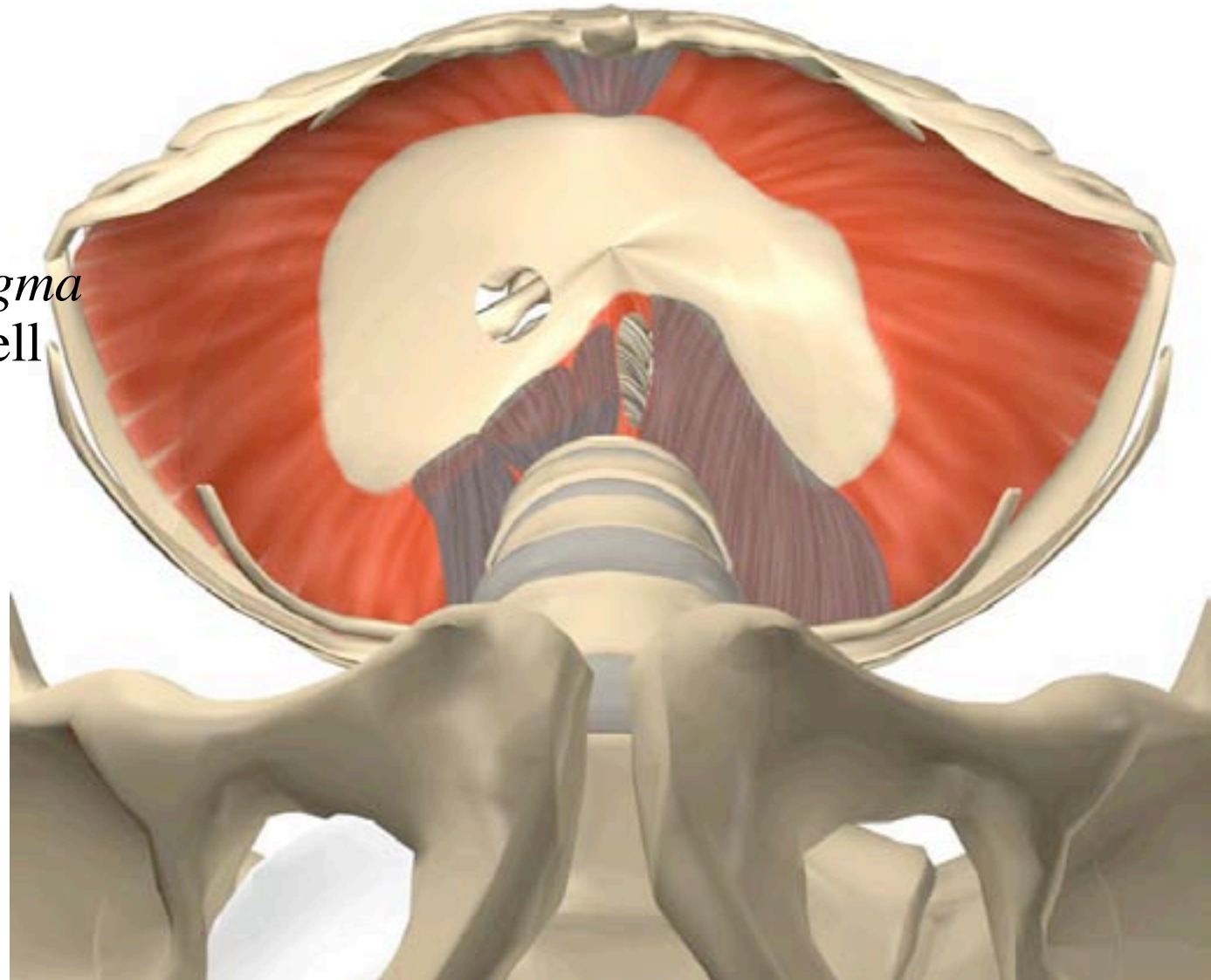

- *M. obliquus abdominis*  
Schräger Bauchmuskel



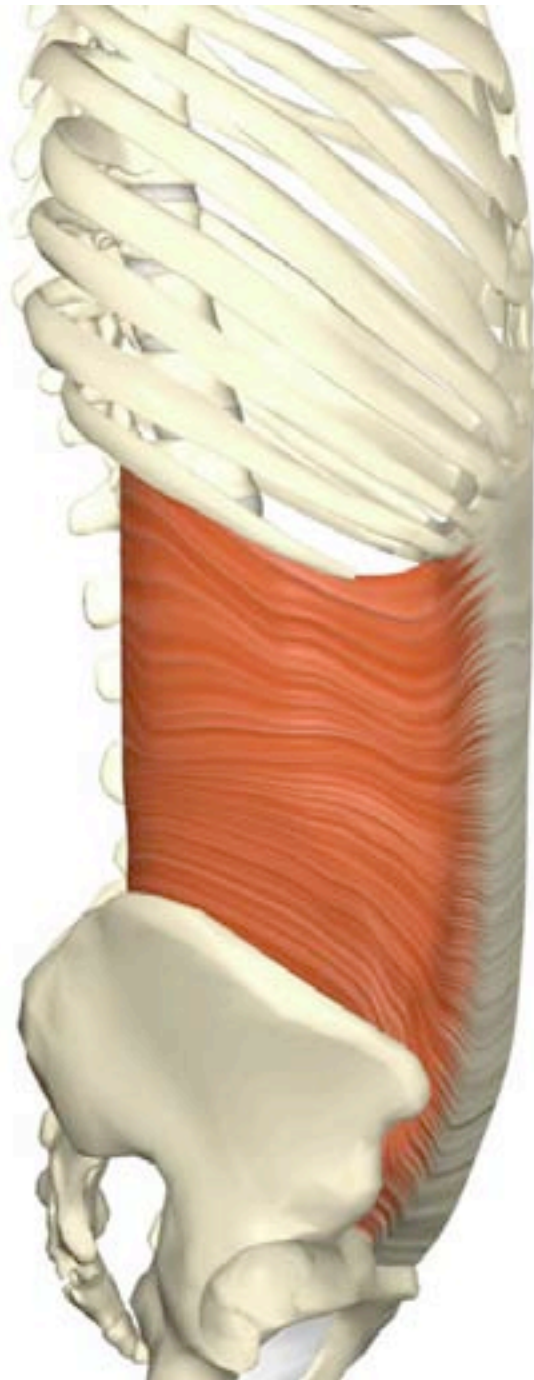

- *M. serratus*  
Sägemuskel



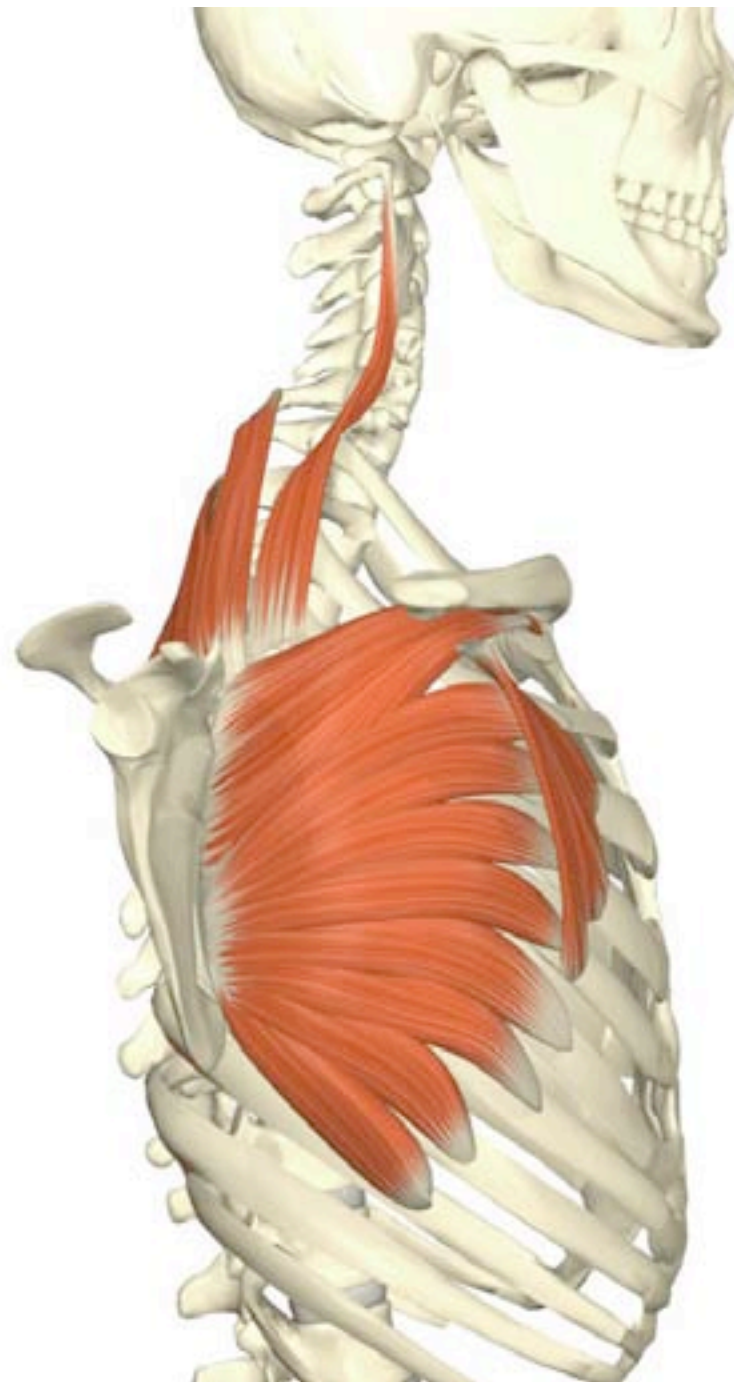

- *M. pectoralis major*  
Großer Brustmuskel



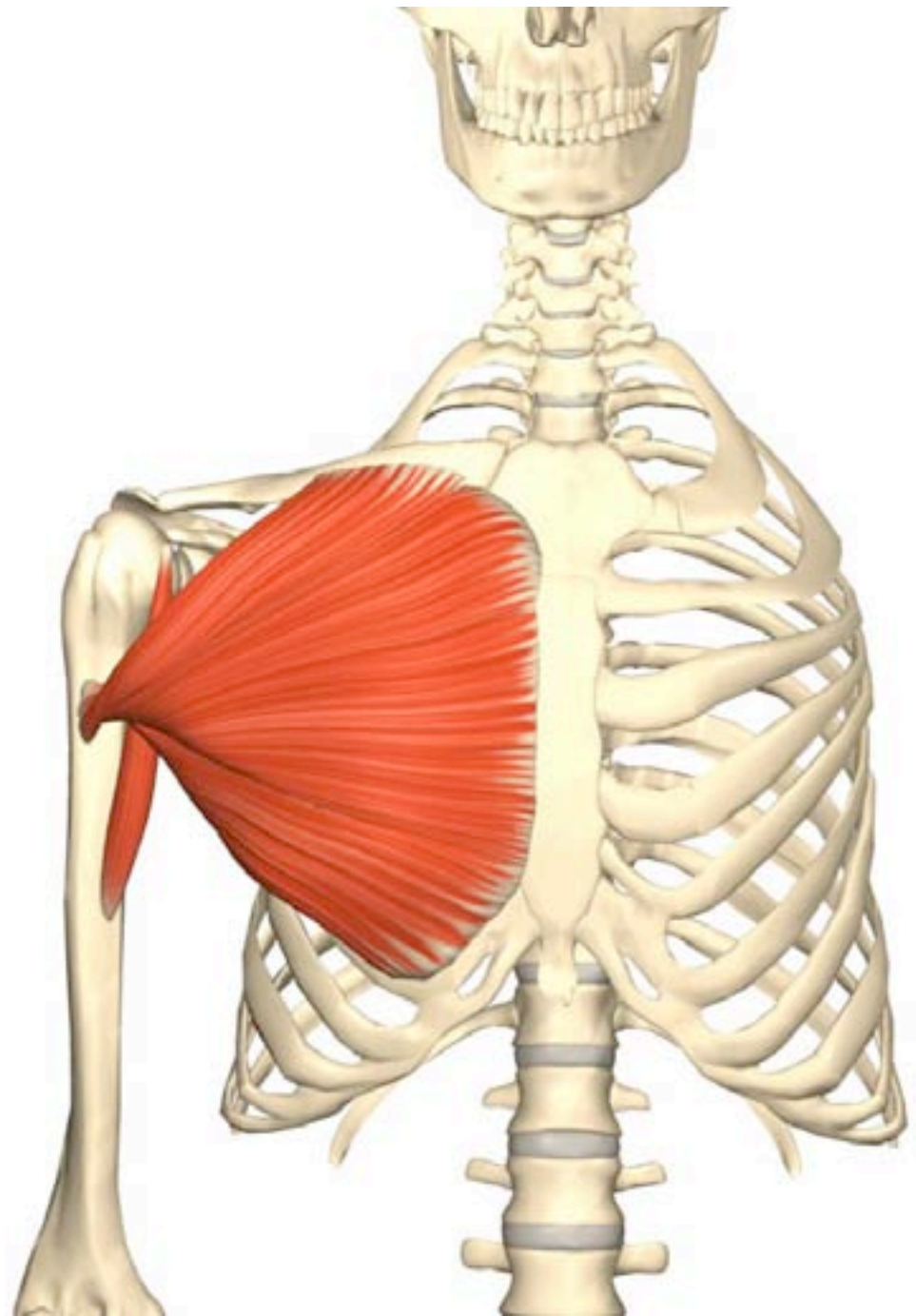

- *M. rectus abdominis*  
Gerader Bauchmuskel

